

Fig. 1

Prefrontal Area

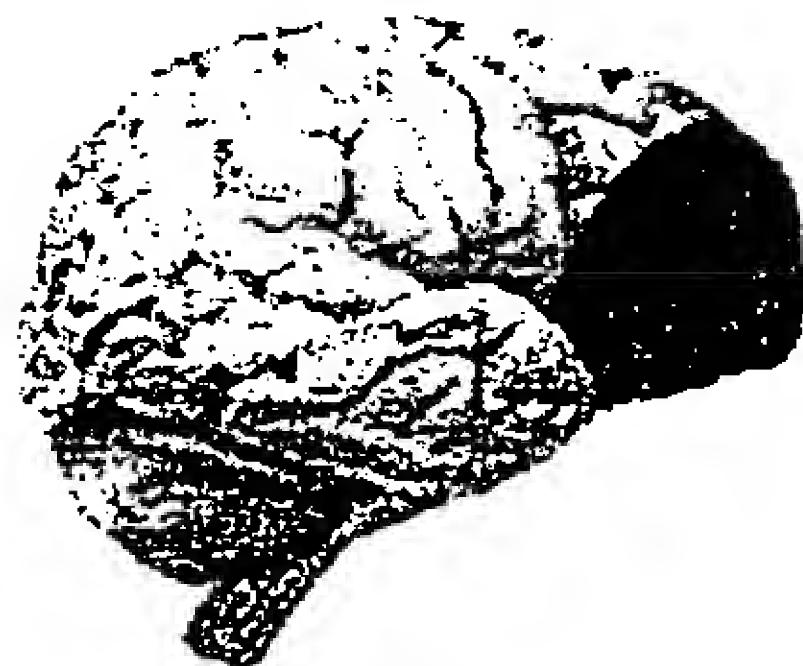

Fig. 2a

Frontal Lobe



Fig. 2b

Sensorimotor

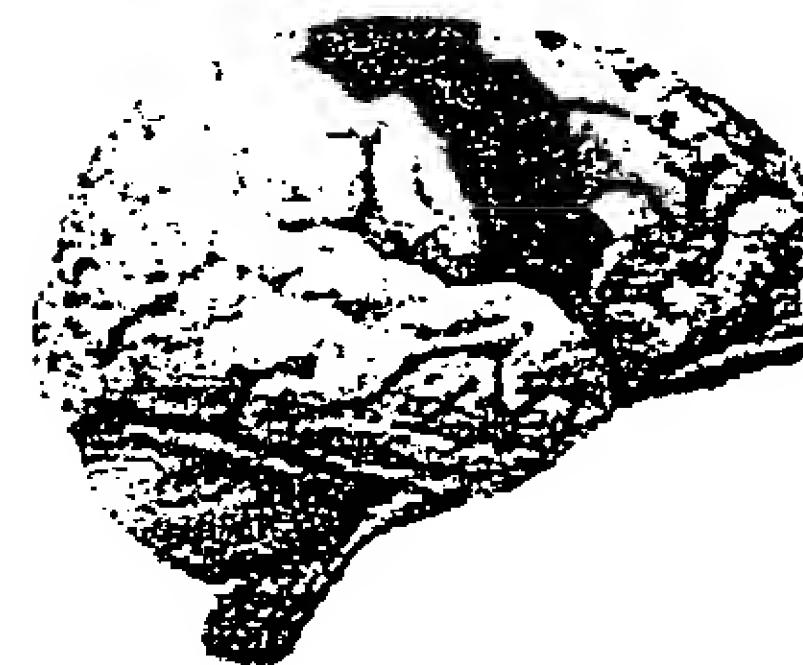

Fig. 2c

Parietal Lobe



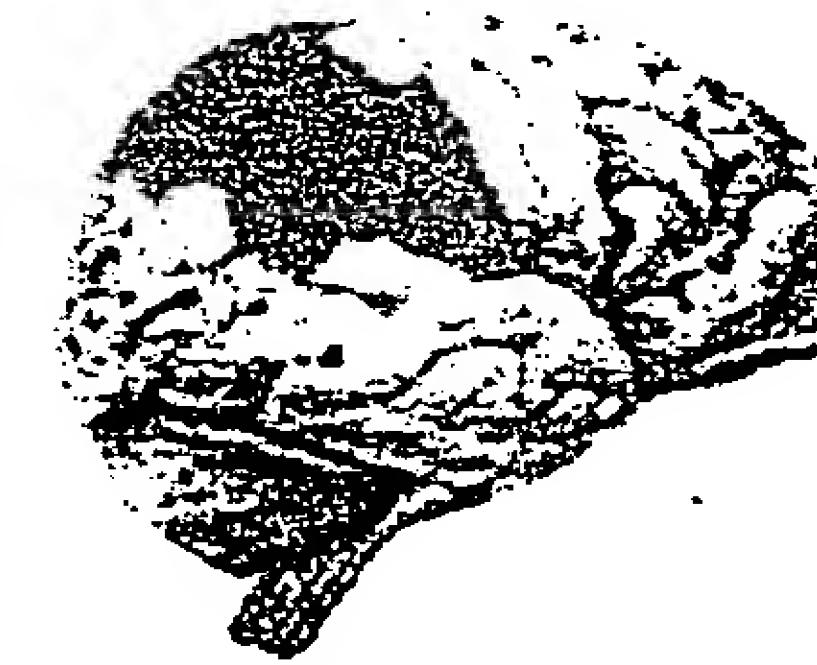

Fig. 2d

Occipital Lobe



Fig. 2e

Temporal Lobe



Fig. 2f

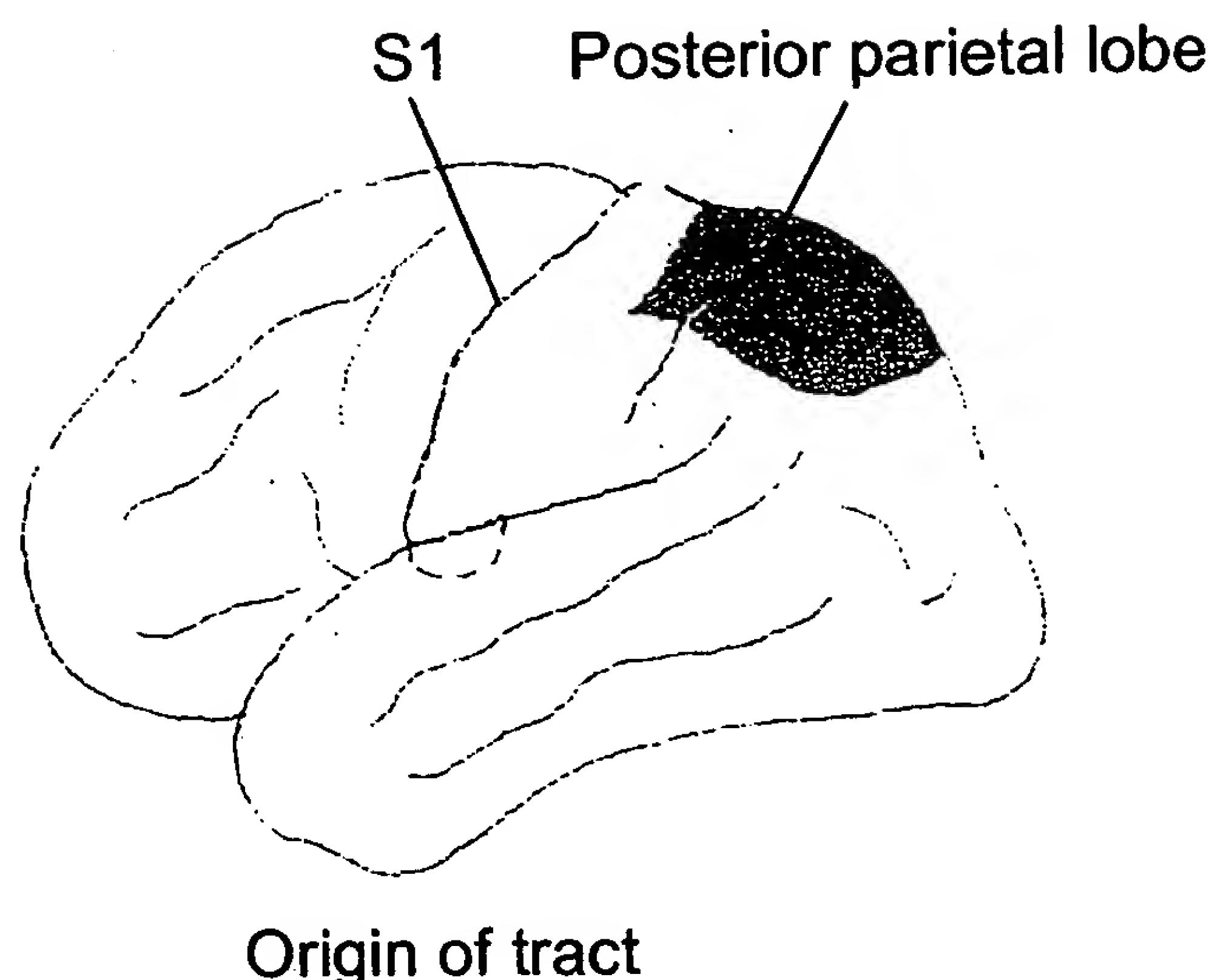

Fig. 3a

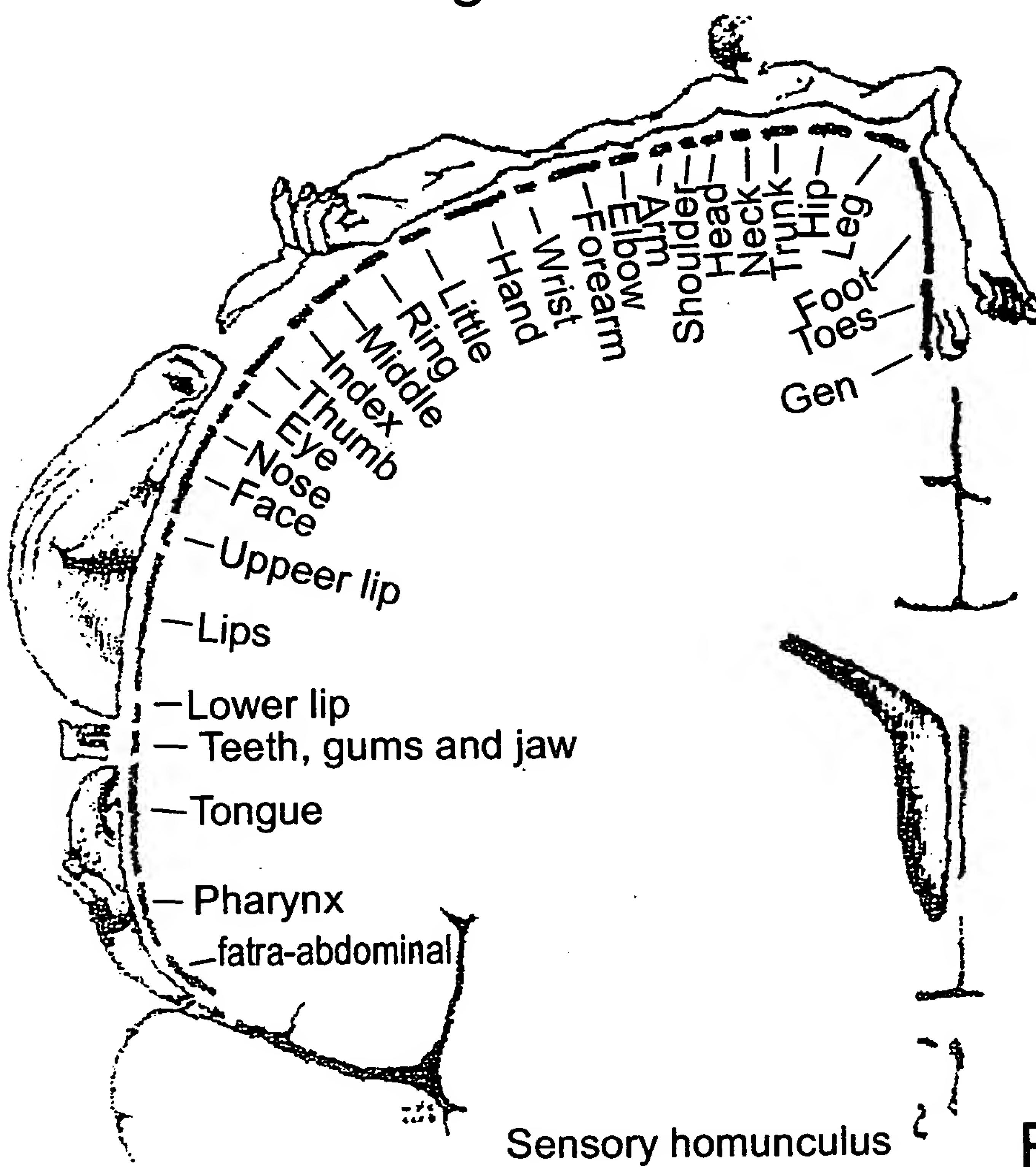

Fig. 3b



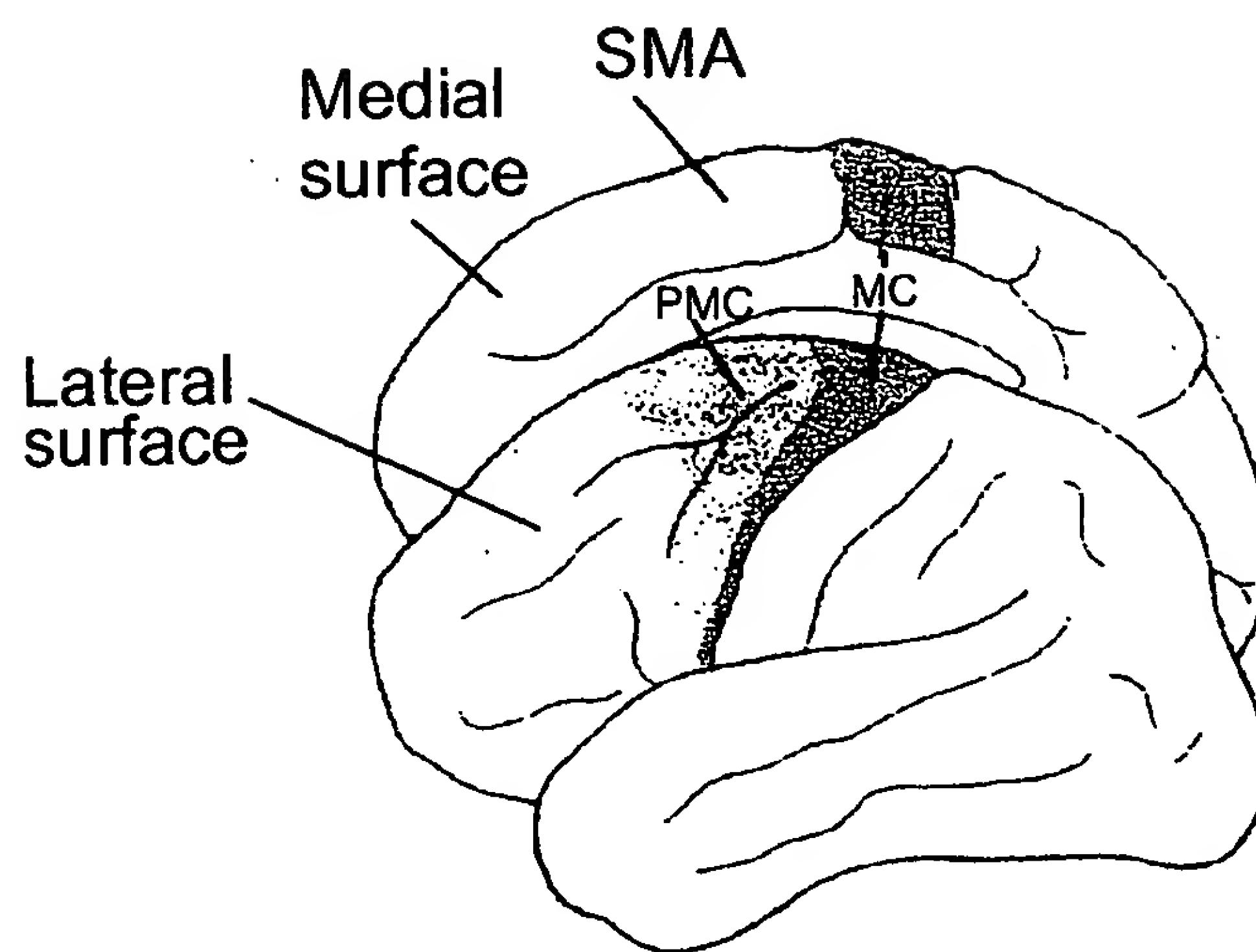

Origin of corticospinal tract

Fig. 4a



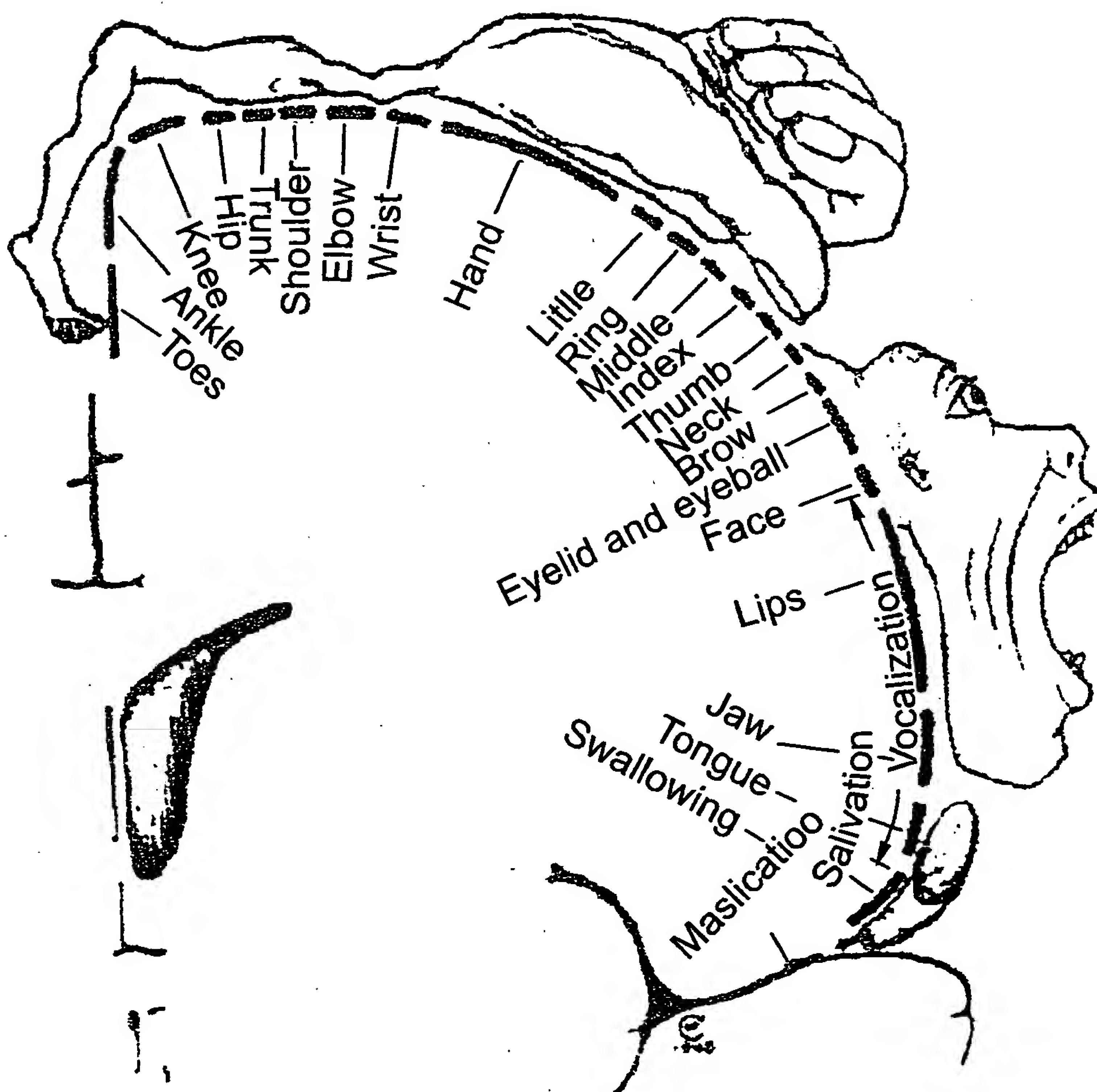

Motor homunculus

Fig. 4b

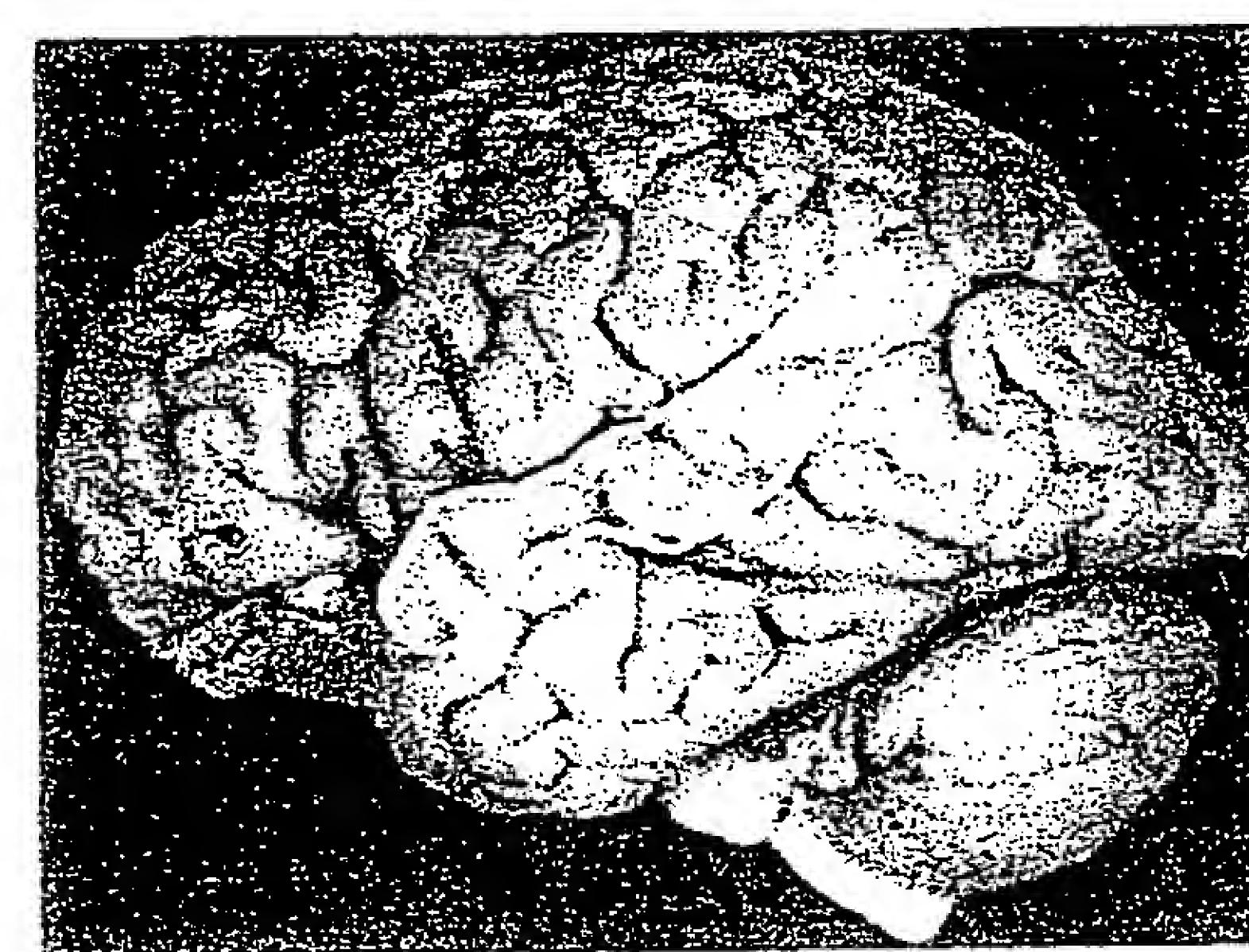

Fig. 5

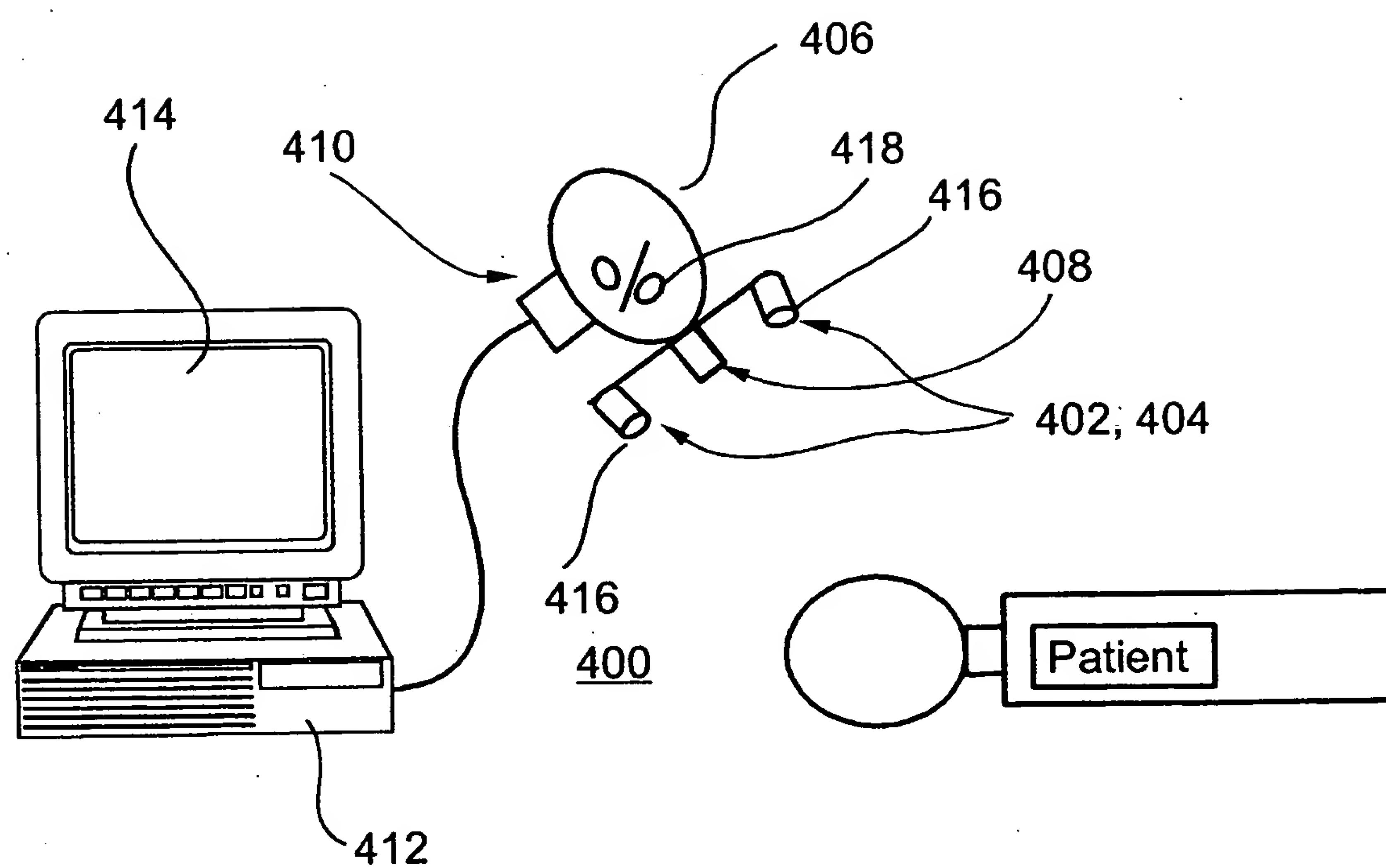

Fig. 6

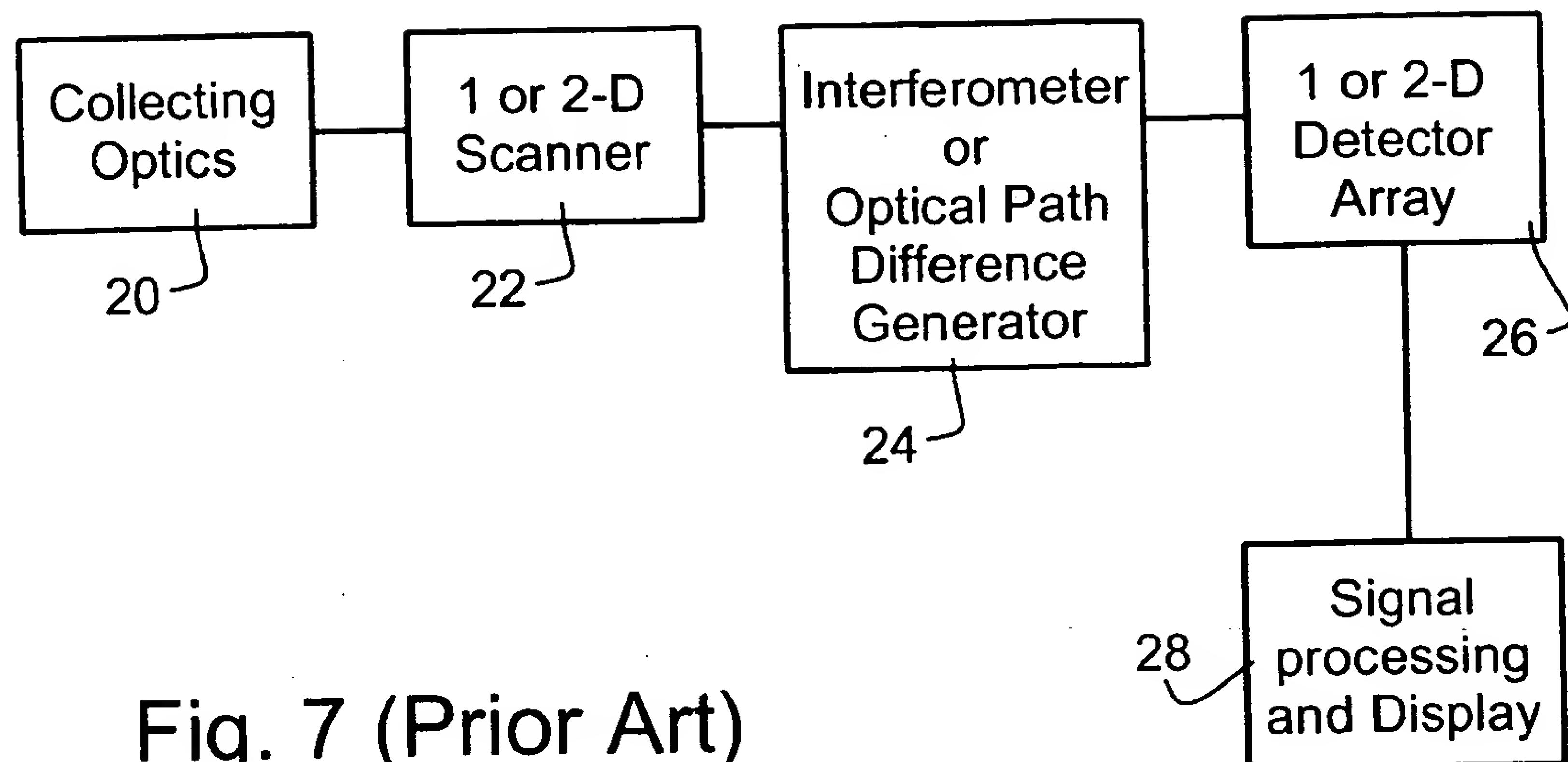

Fig. 7 (Prior Art)

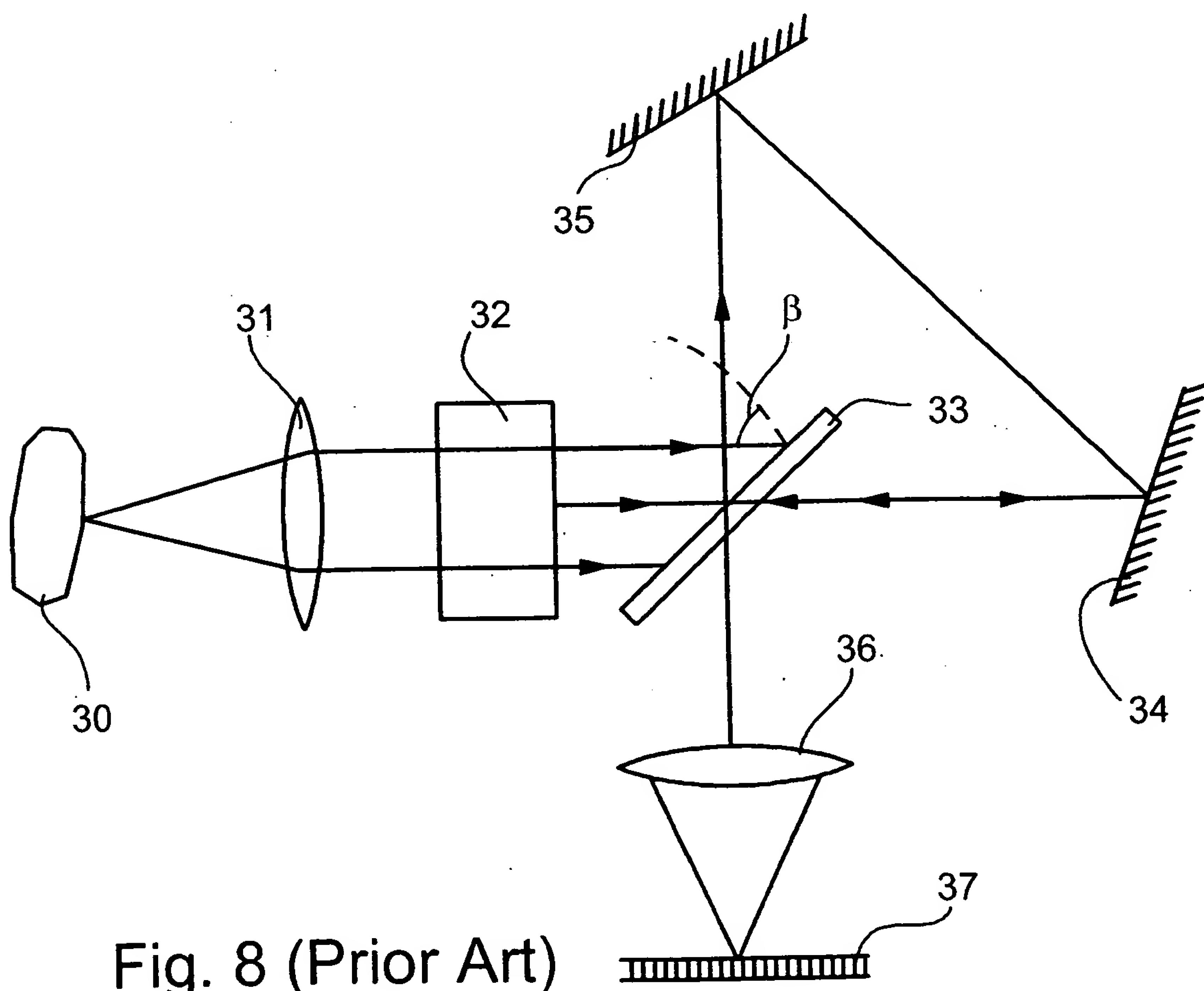

Fig. 8 (Prior Art)

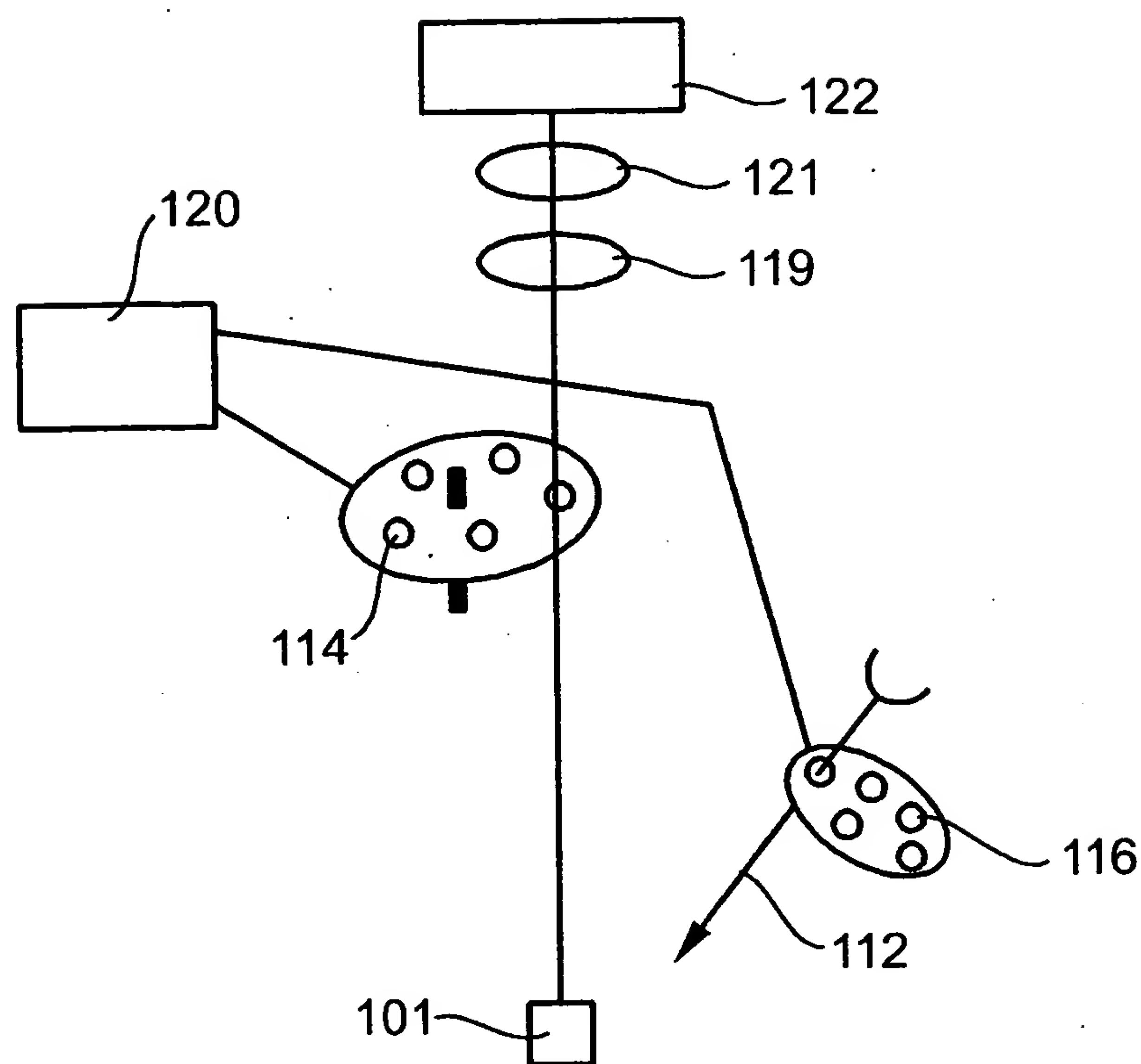

Fig. 9



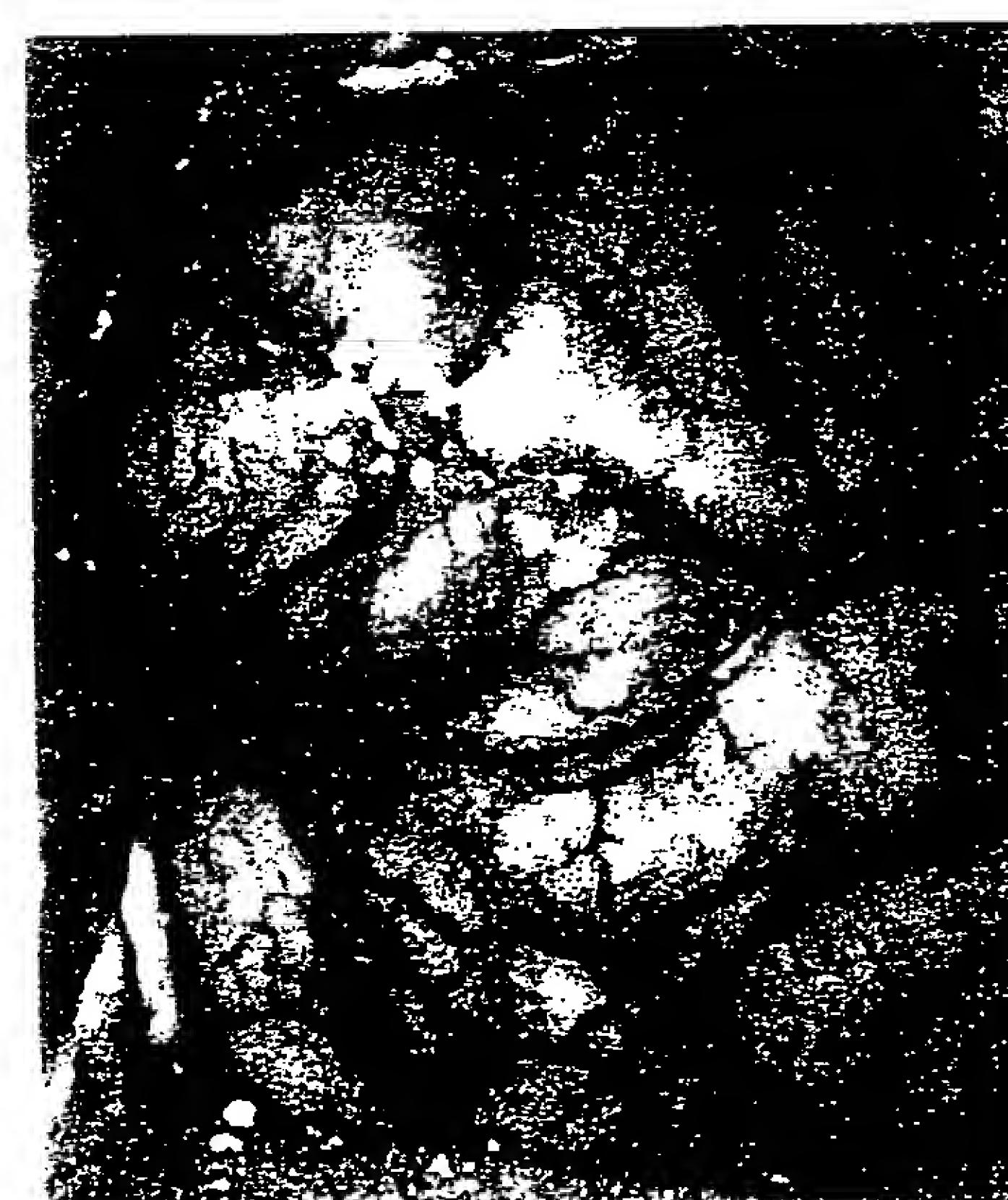

Fig. 10

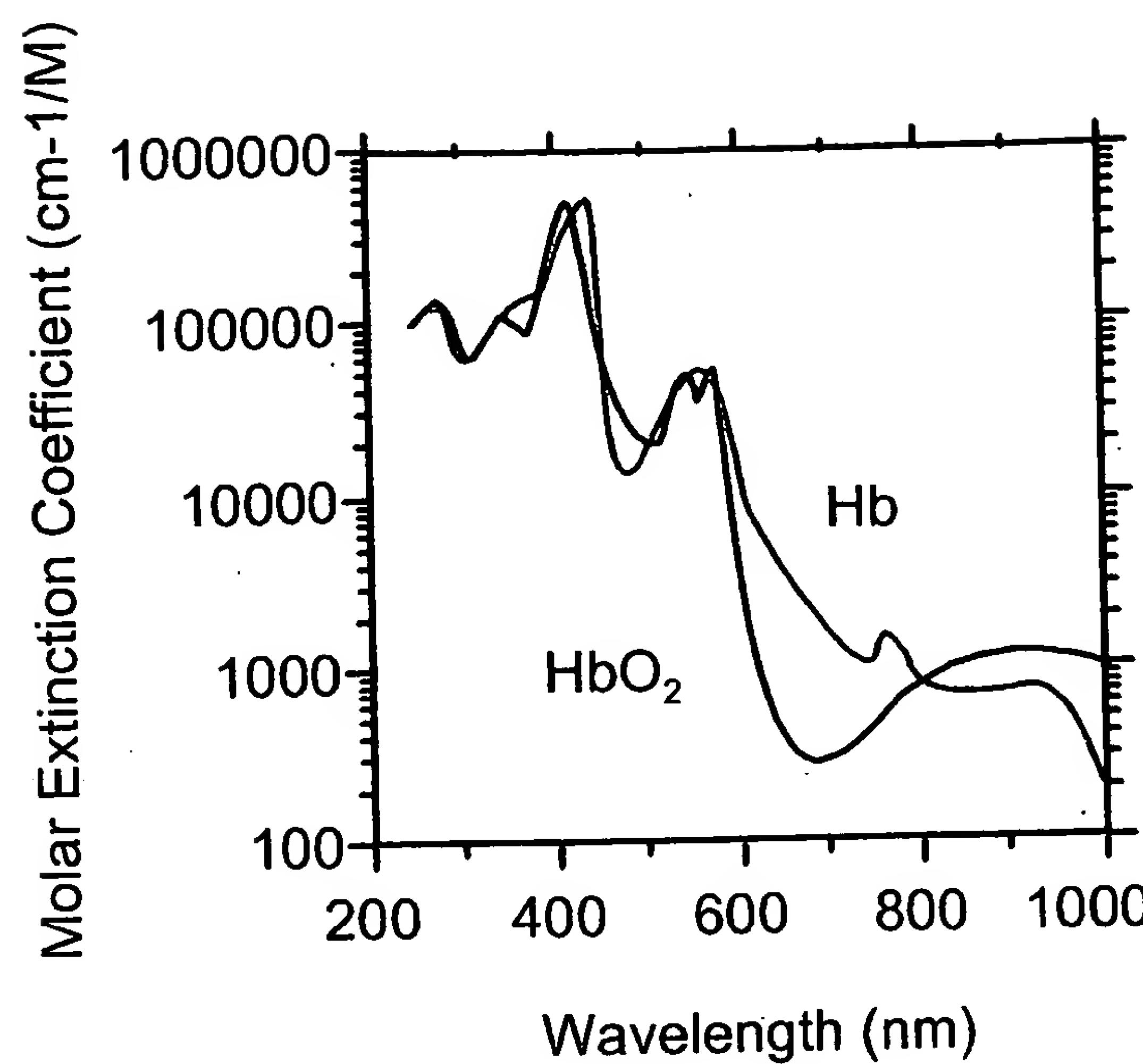

Fig. 11

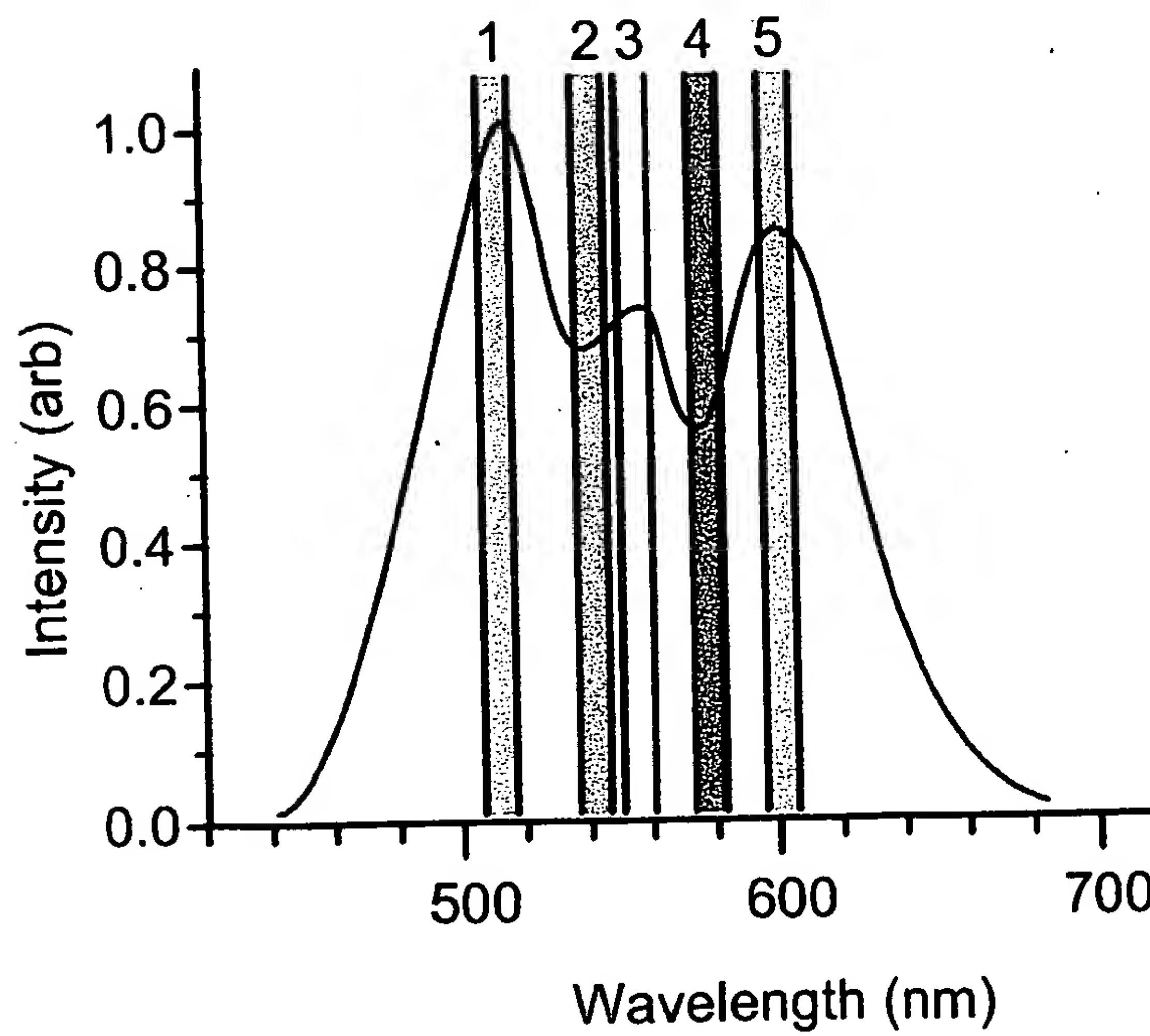

Fig. 12

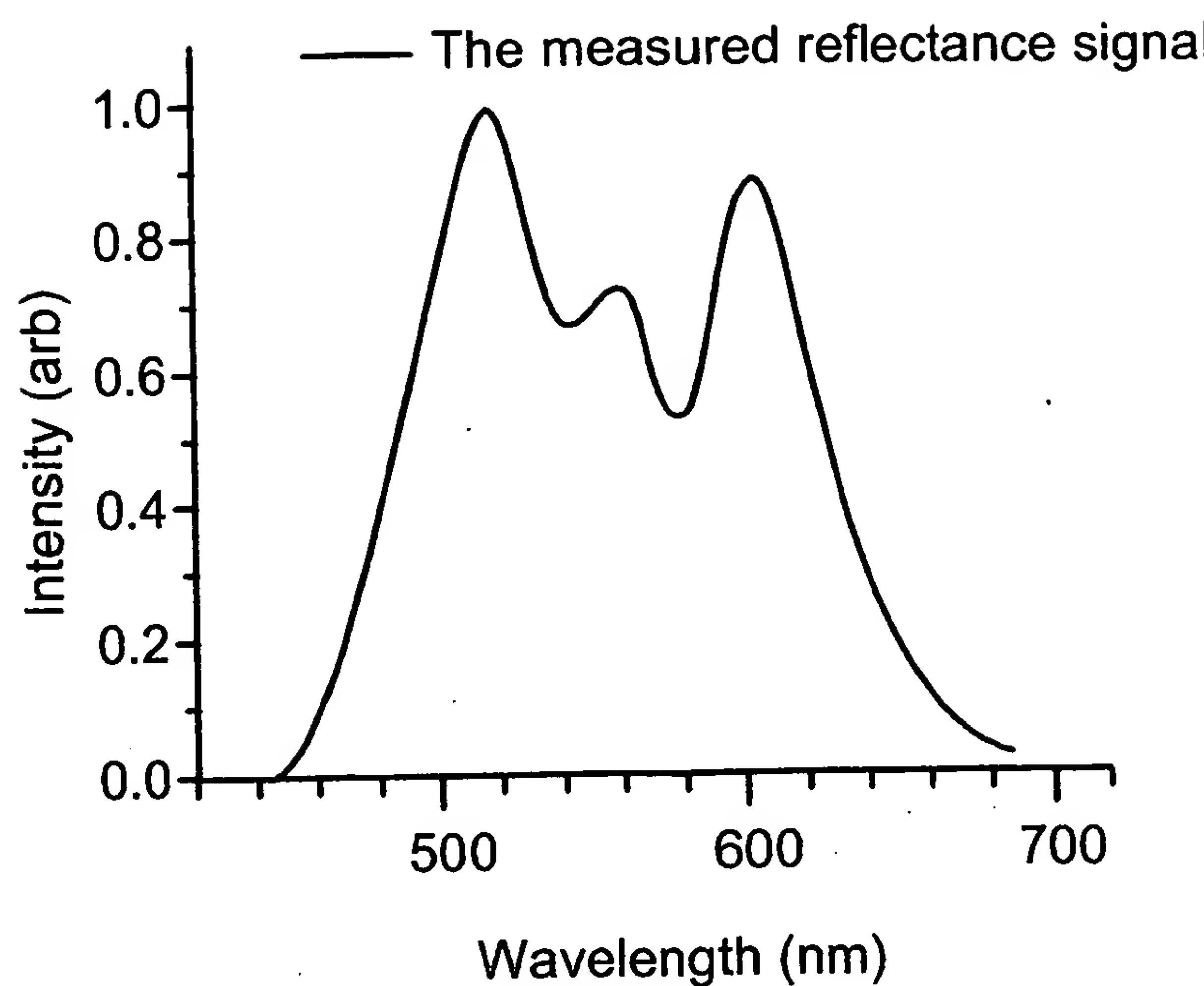

Fig. 13a

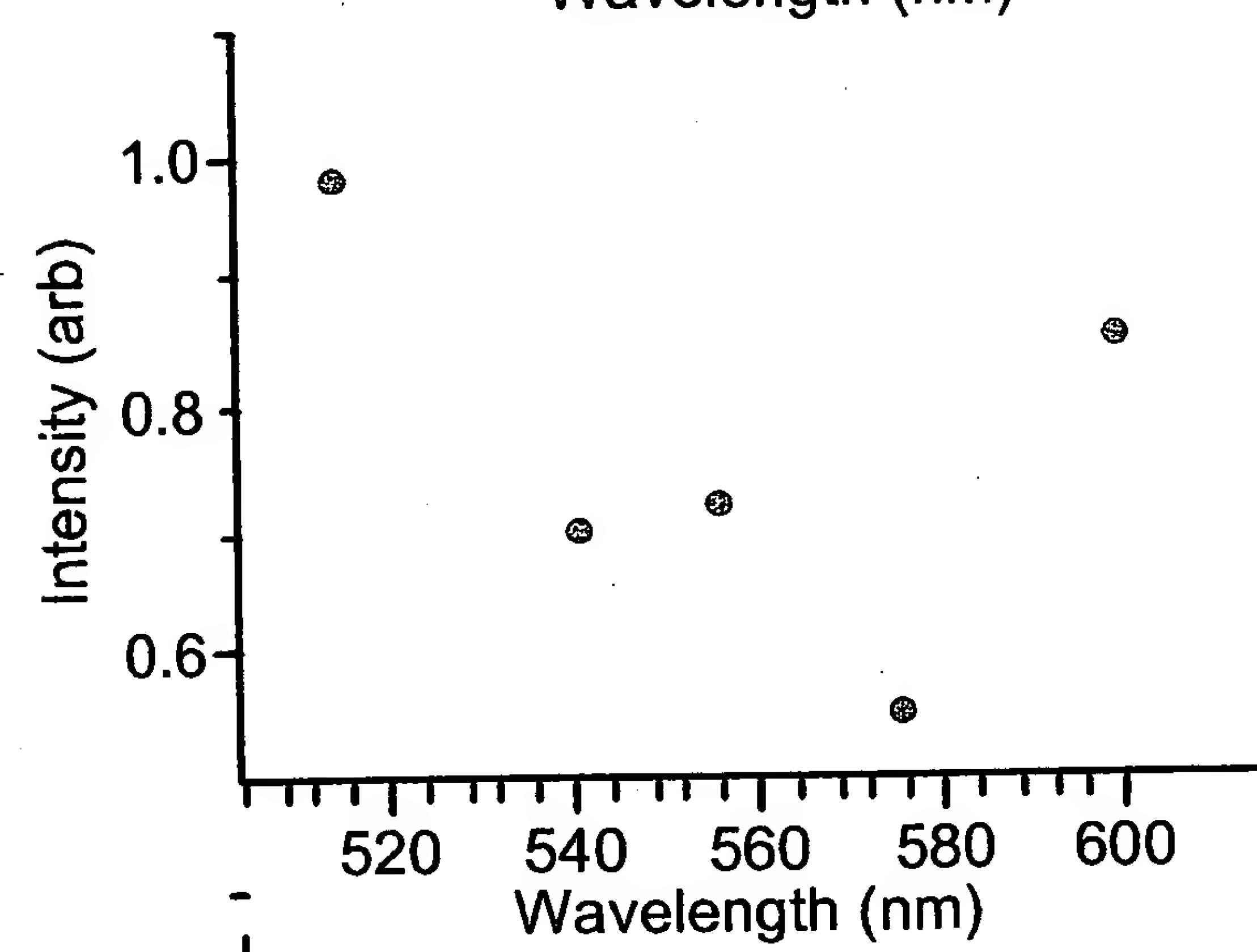

Fig. 13b

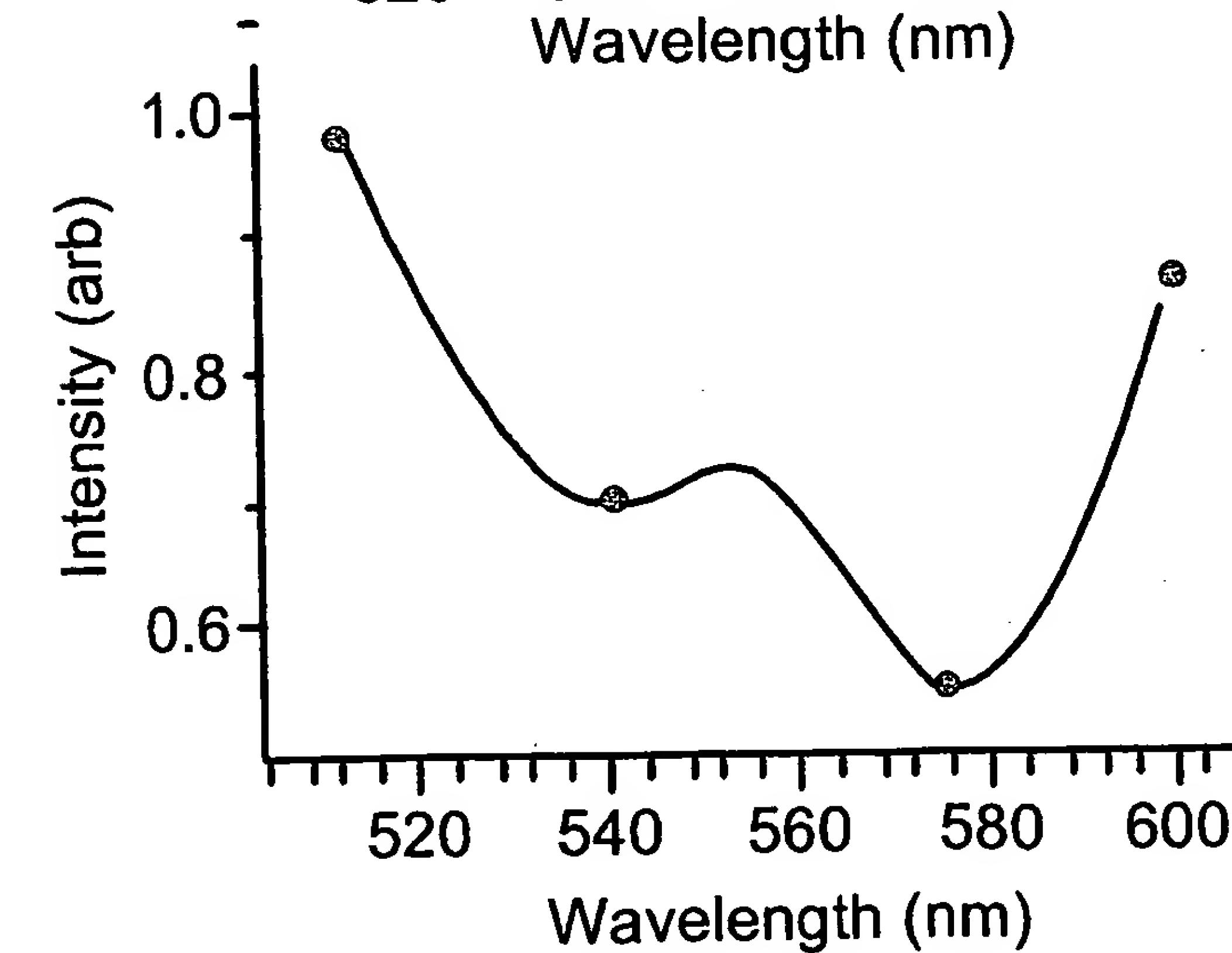

Fig. 13c

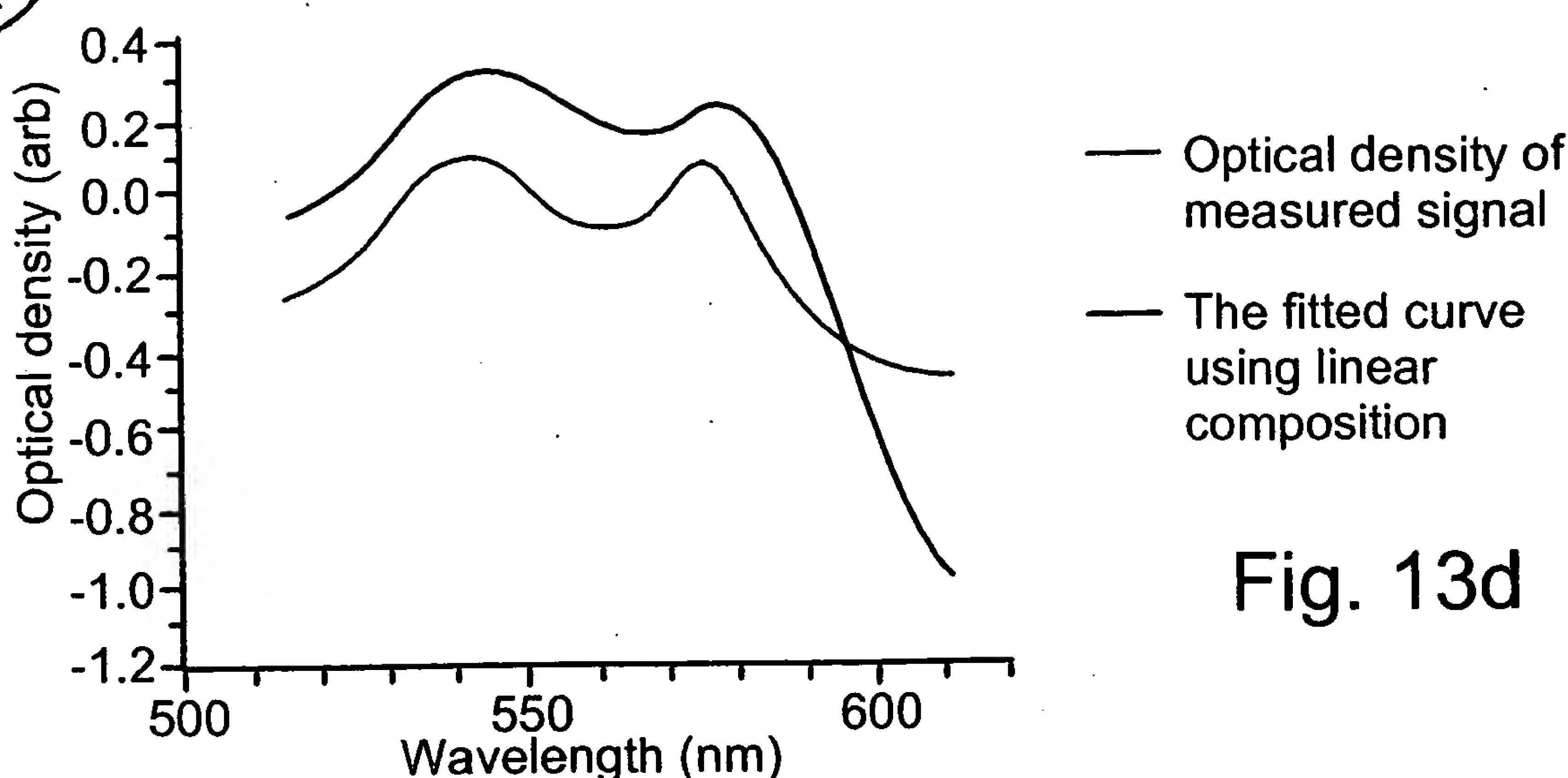

Fig. 13d

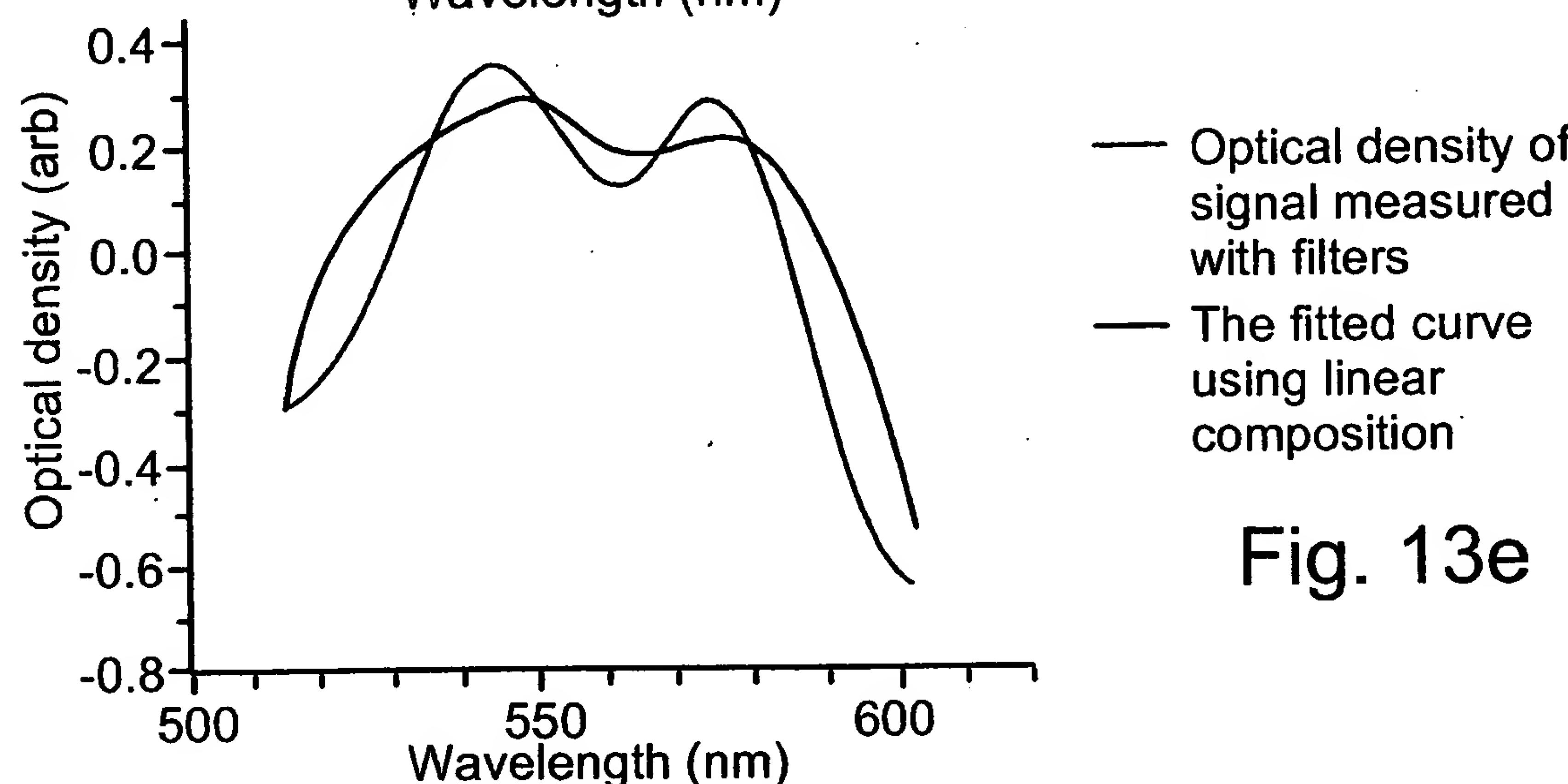

Fig. 13e

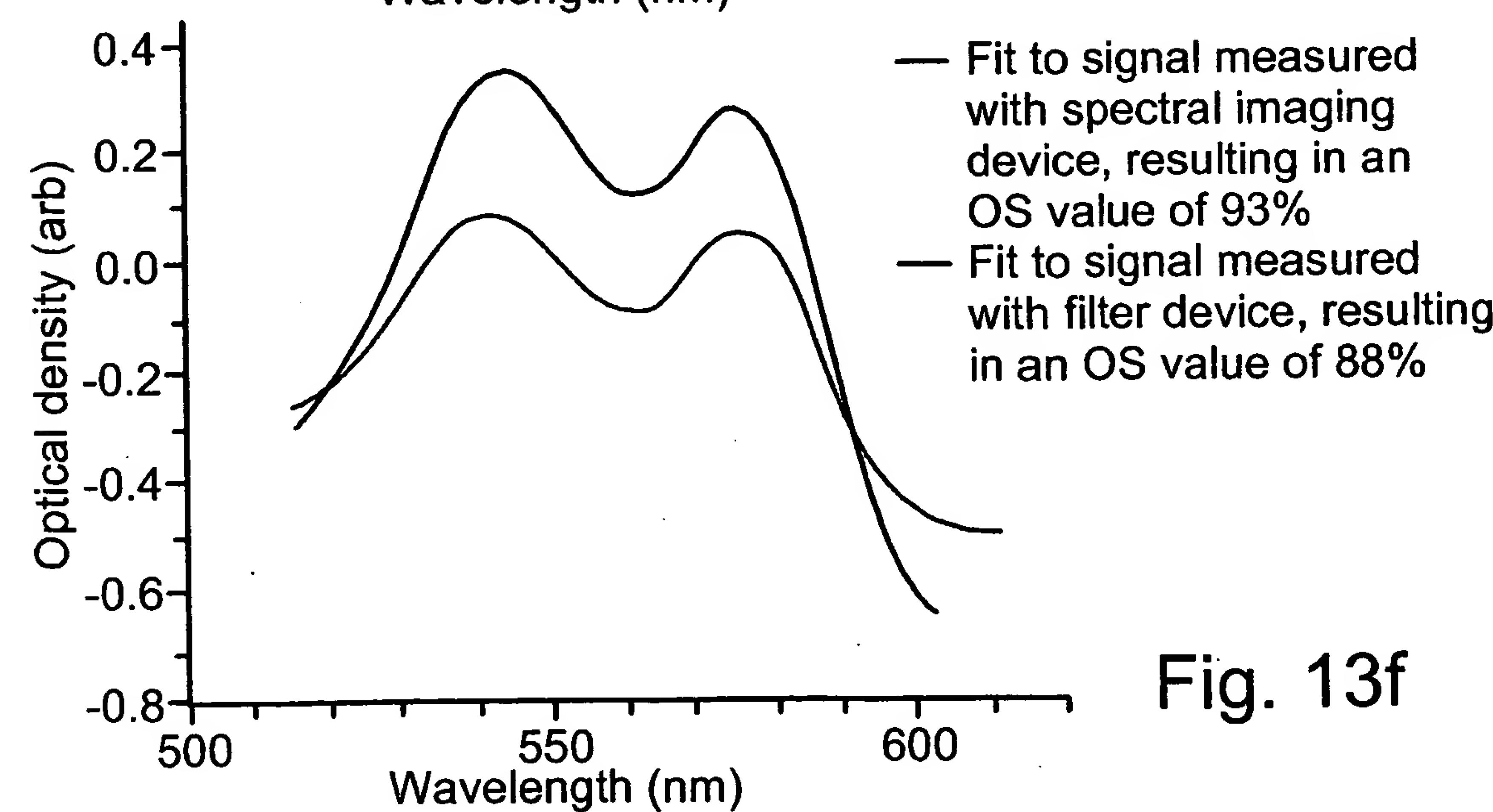

Fig. 13f

Fig. 14



Fig. 15



Fig. 16



Fig. 17



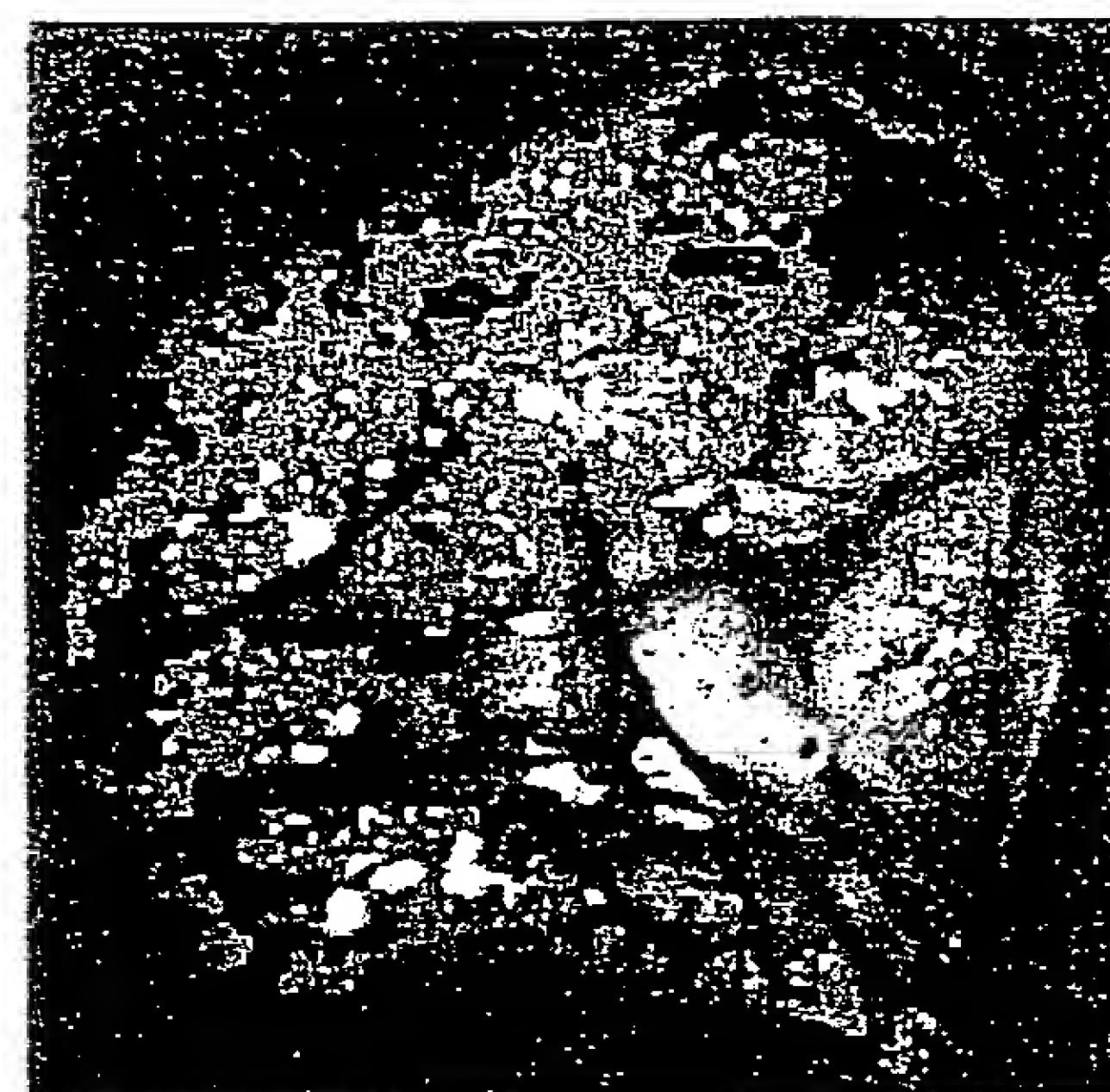

Fig. 18



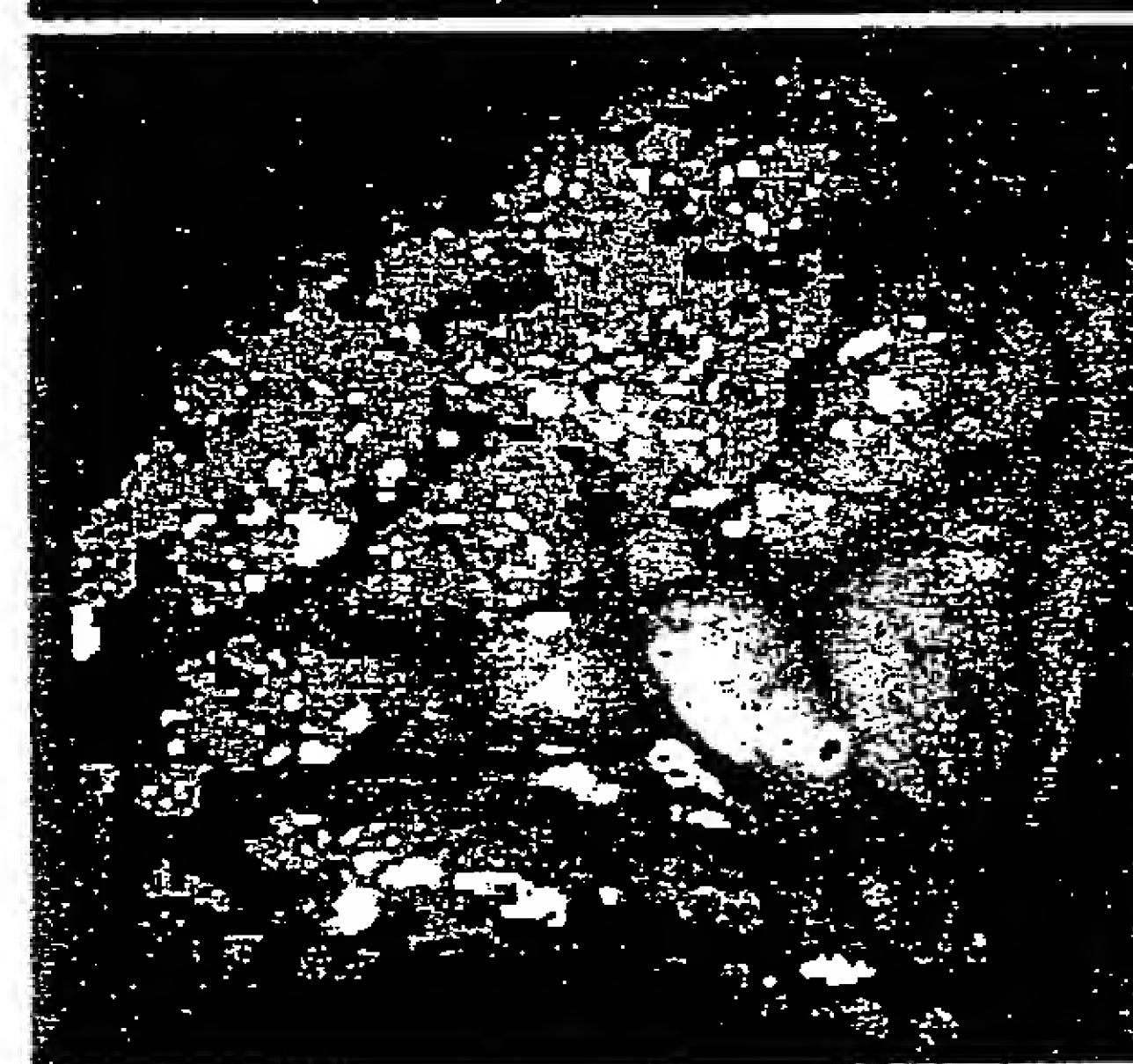

Fig. 19



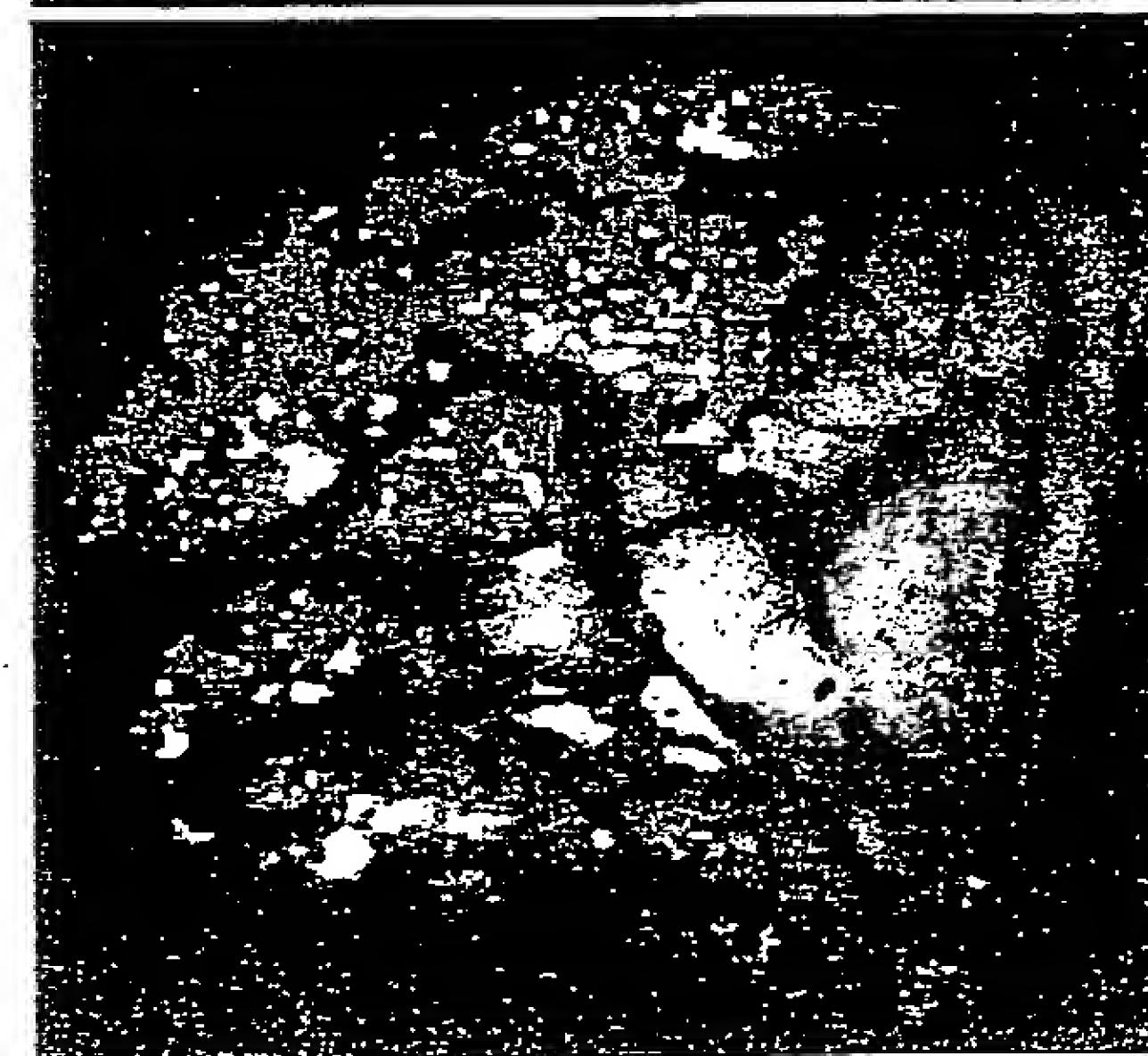

Fig. 20



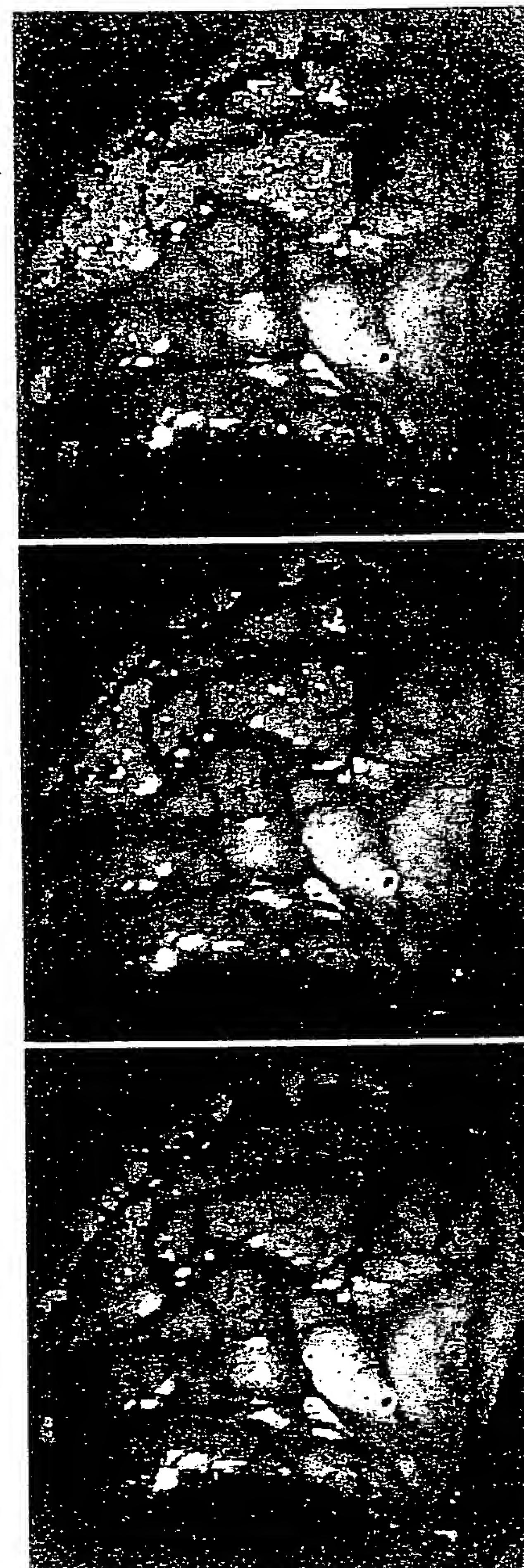

Fig. 21

Fig. 22



Fig. 23

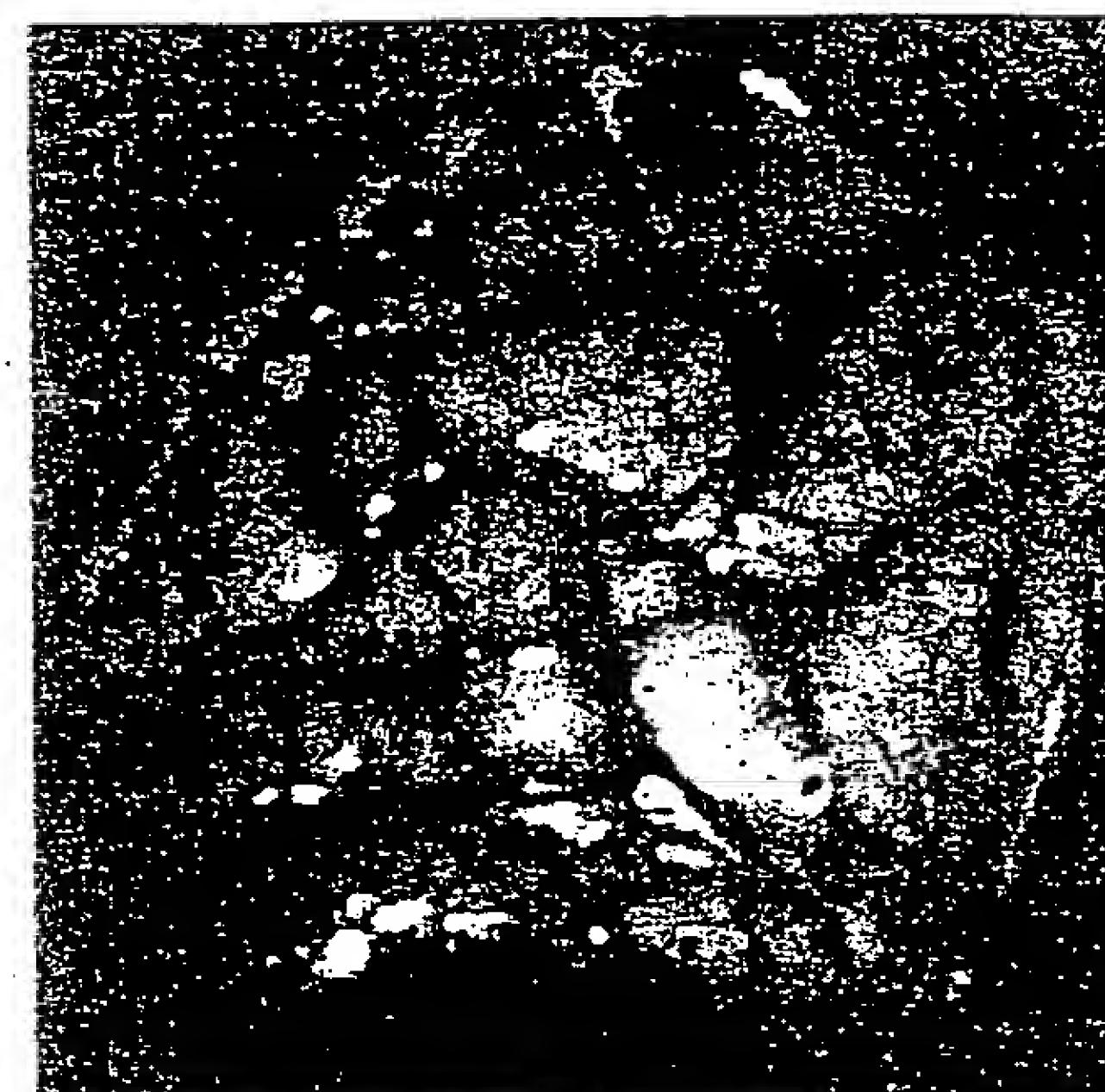

Fig. 24

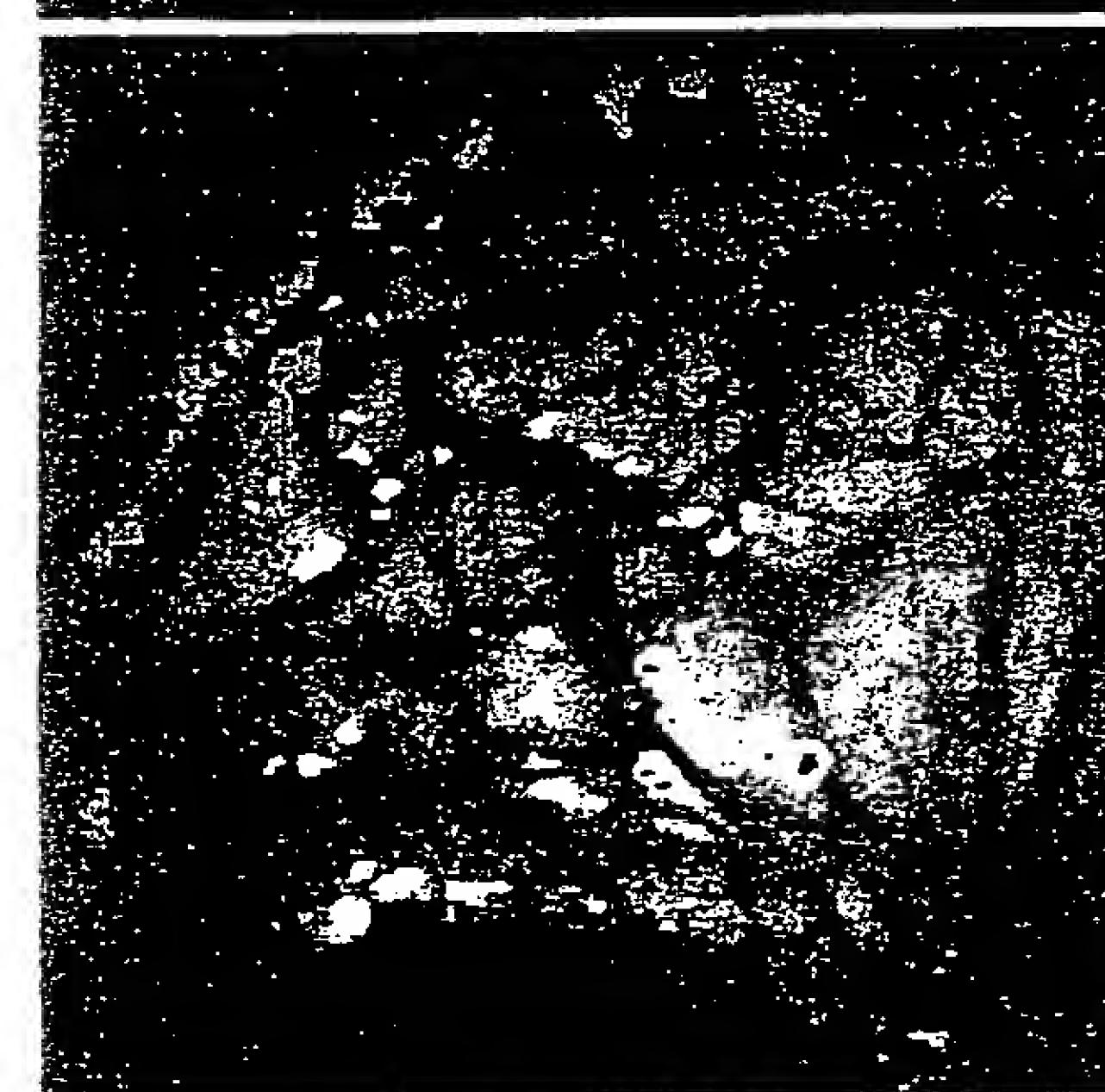

Fig. 25





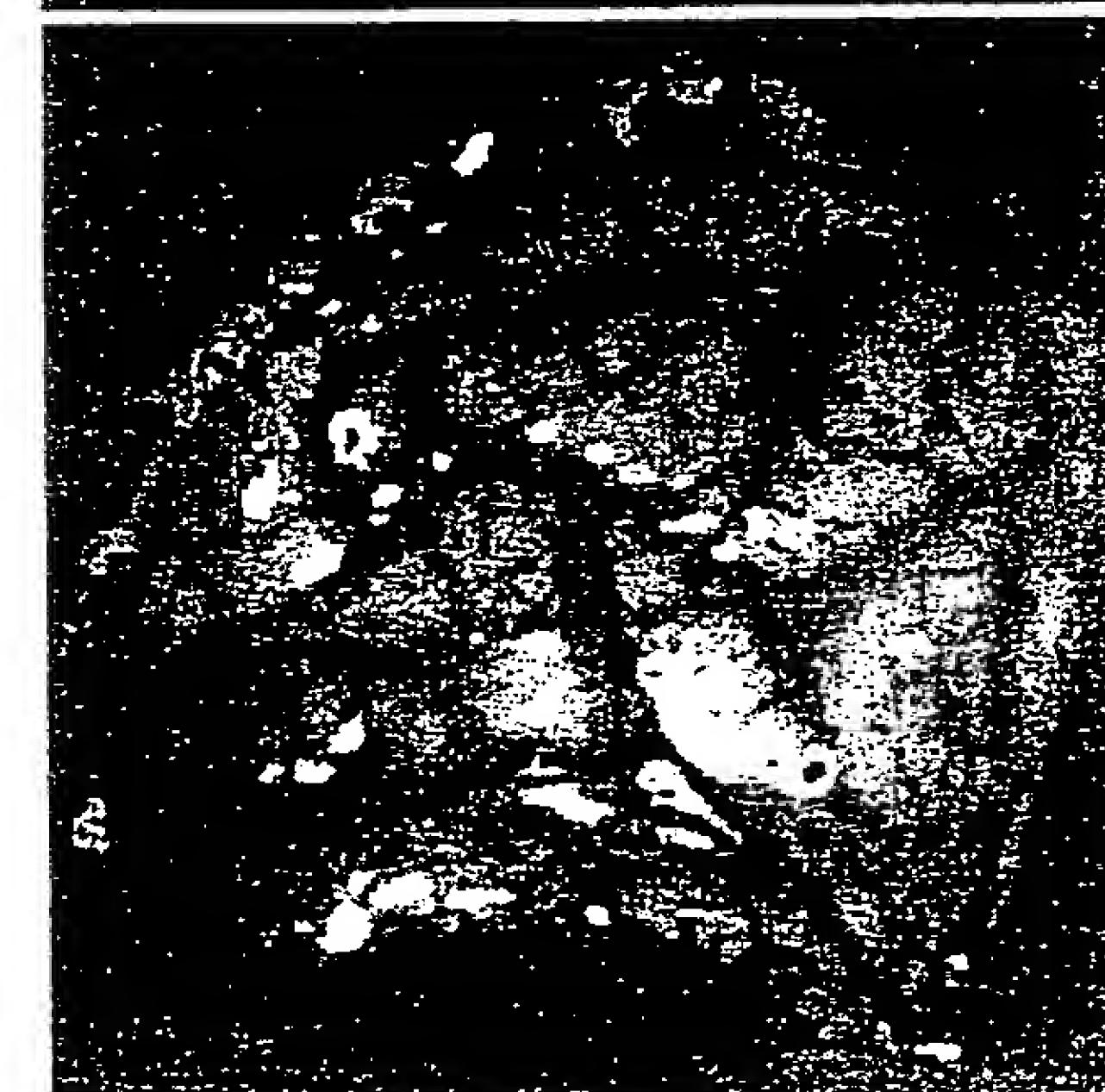

Fig. 26

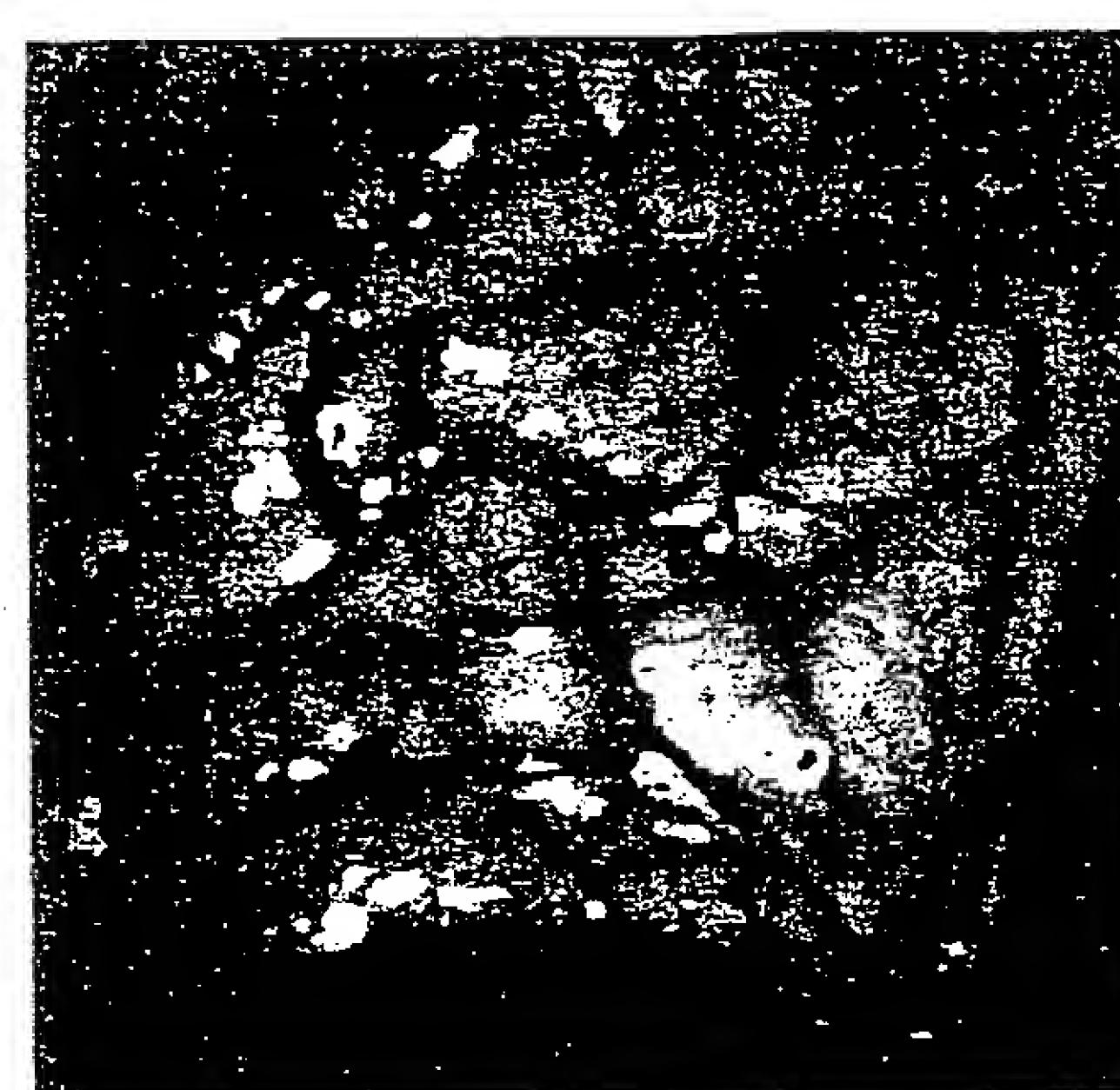

Fig. 27



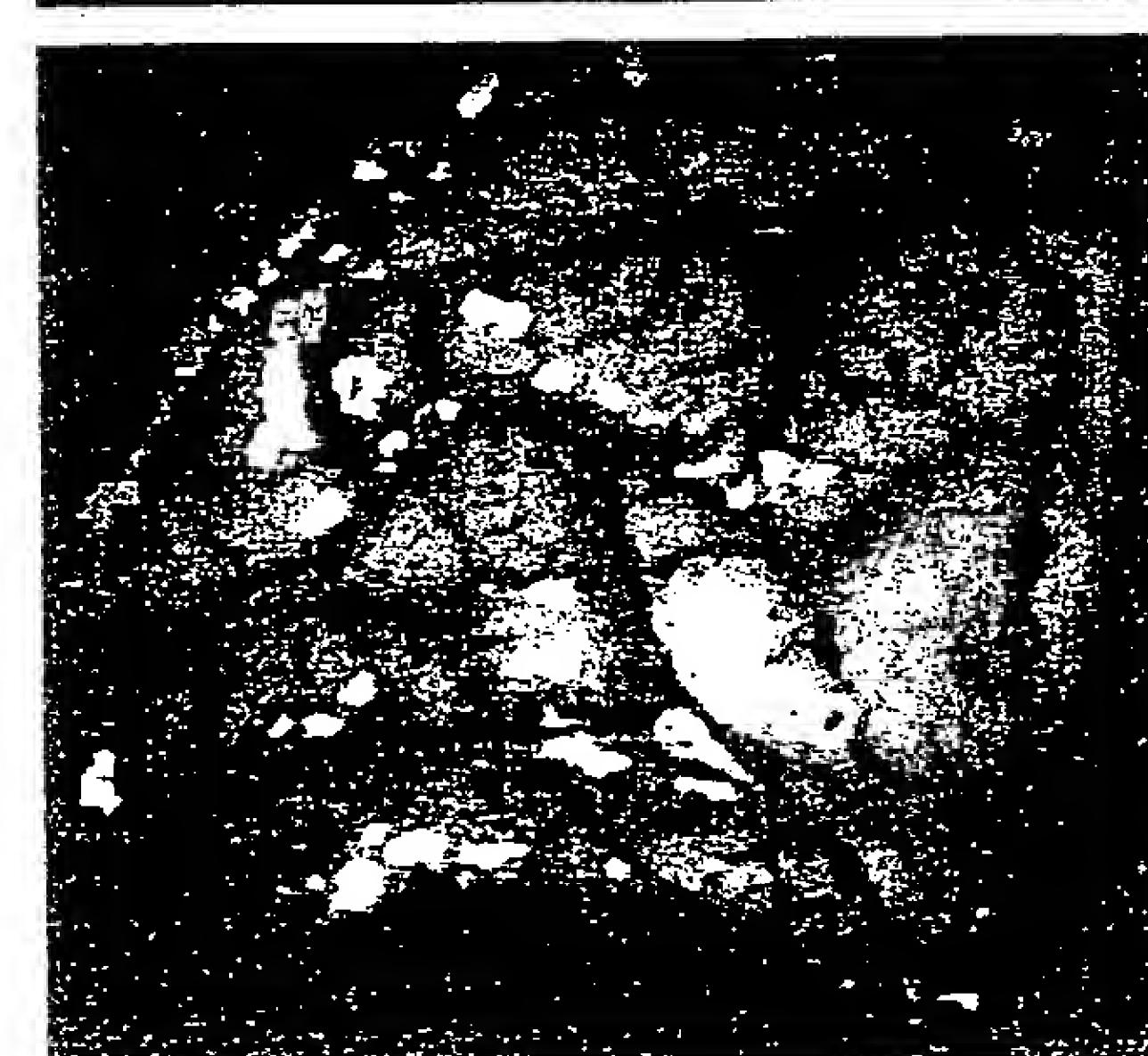

Fig. 28



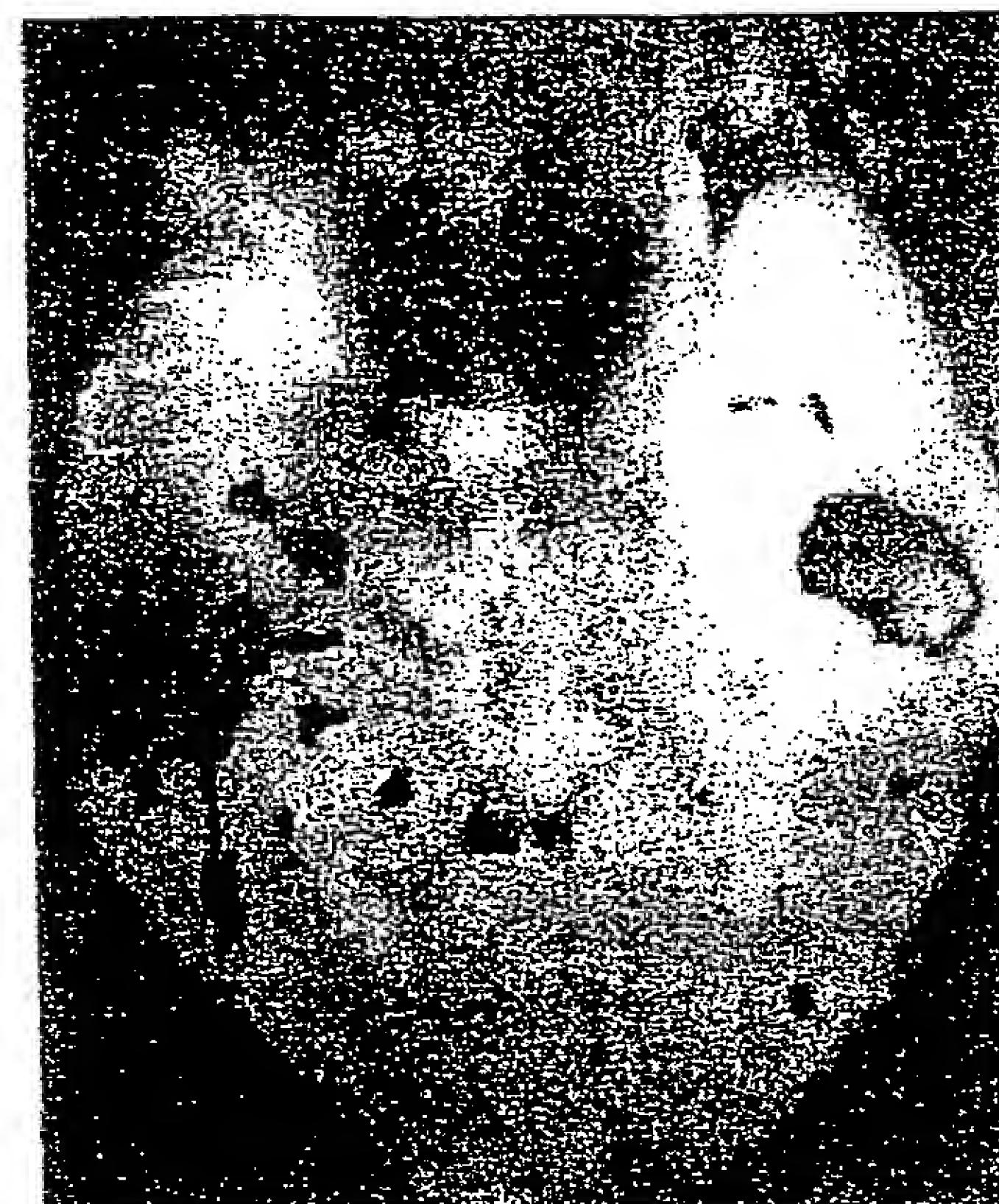

Fig. 29

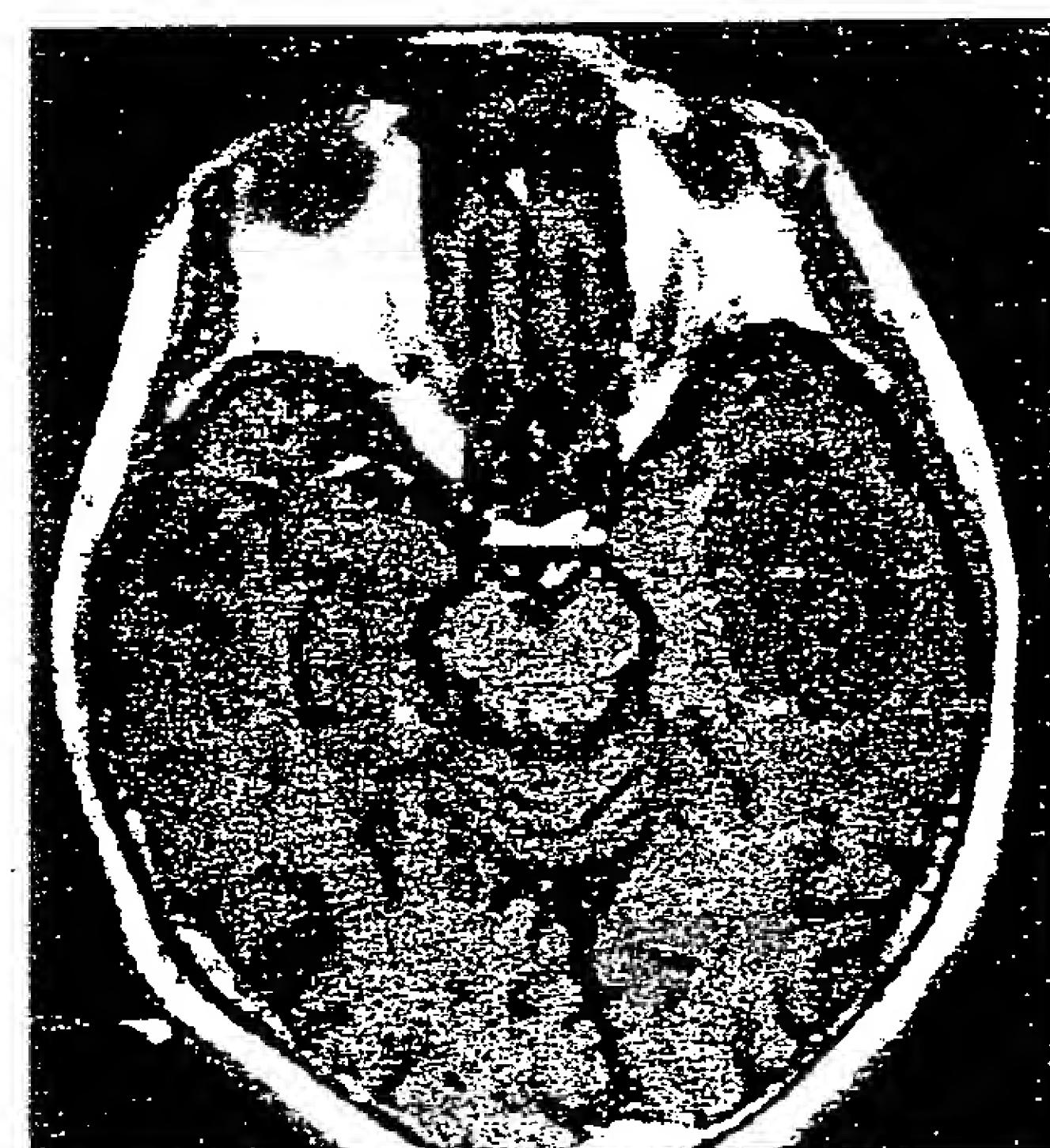

Fig. 30





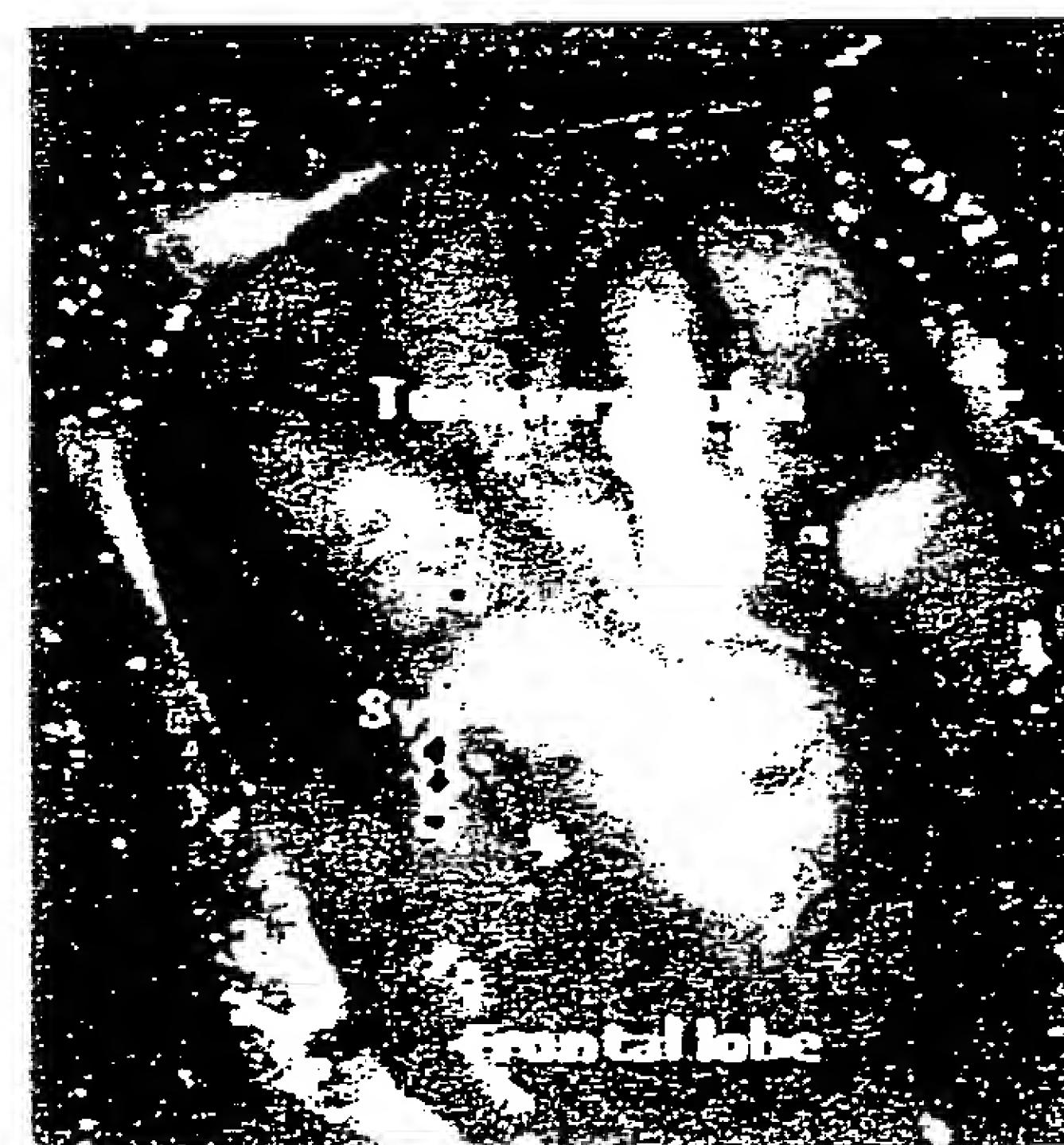

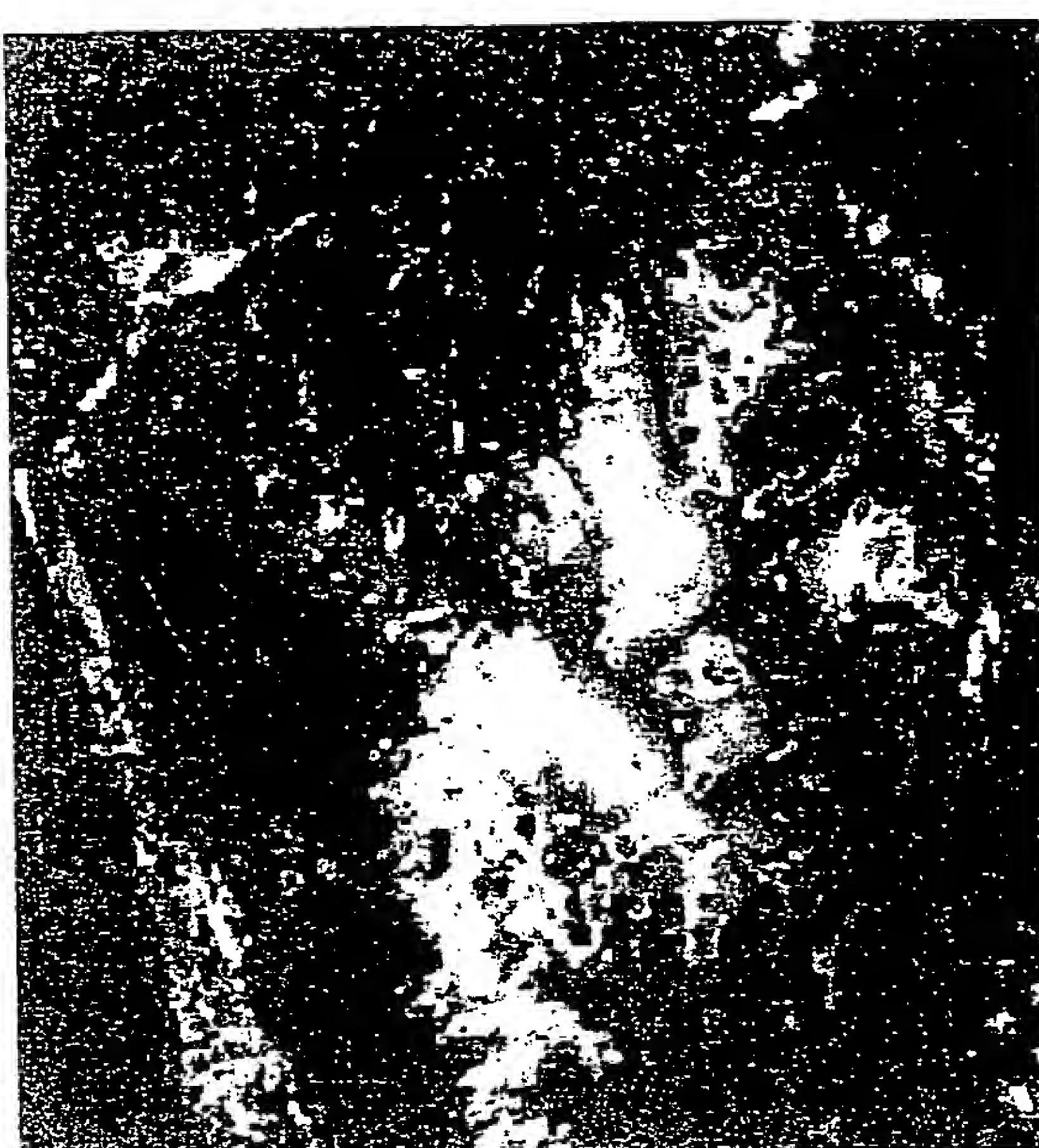

Fig. 31



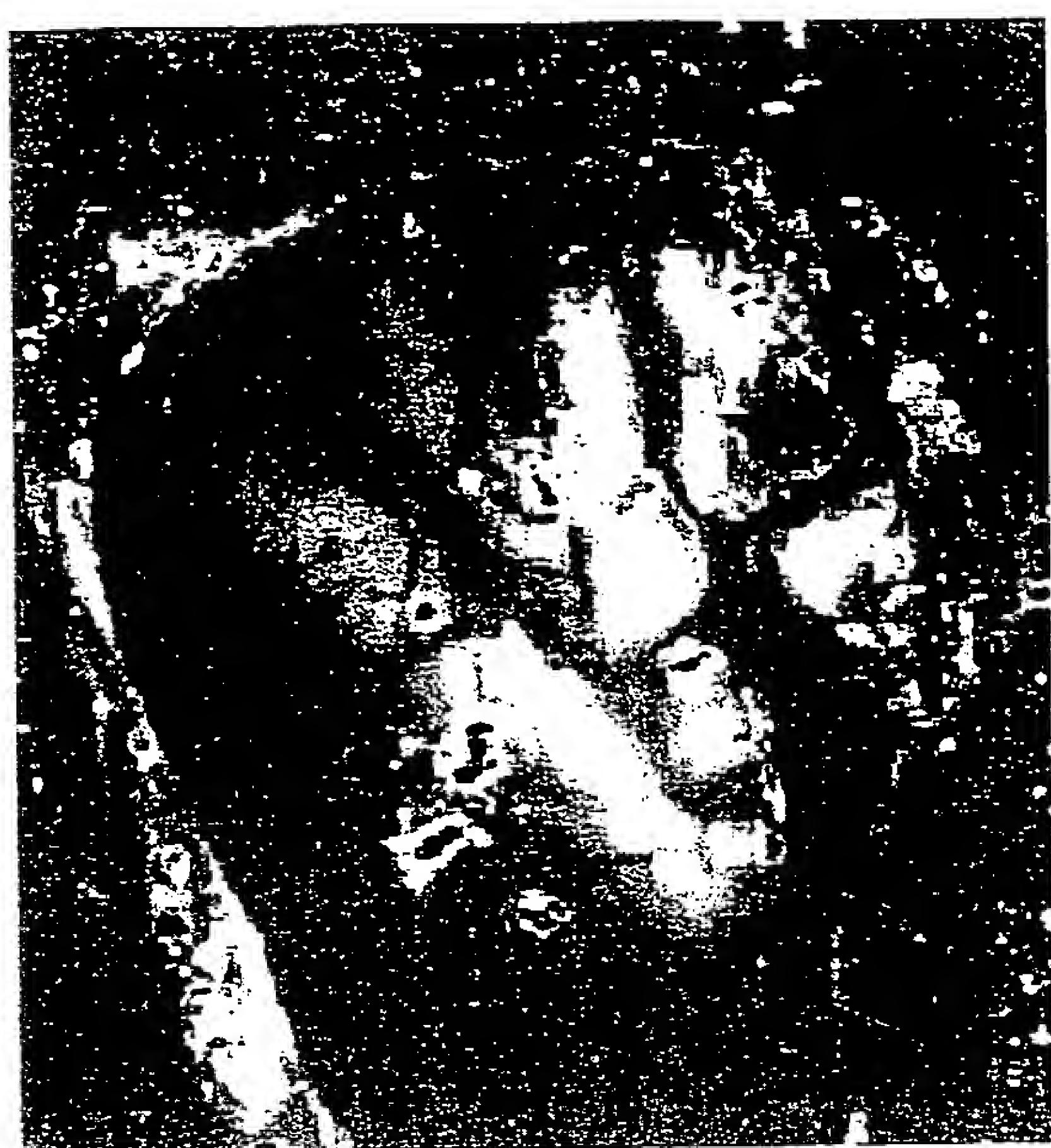

Fig. 32

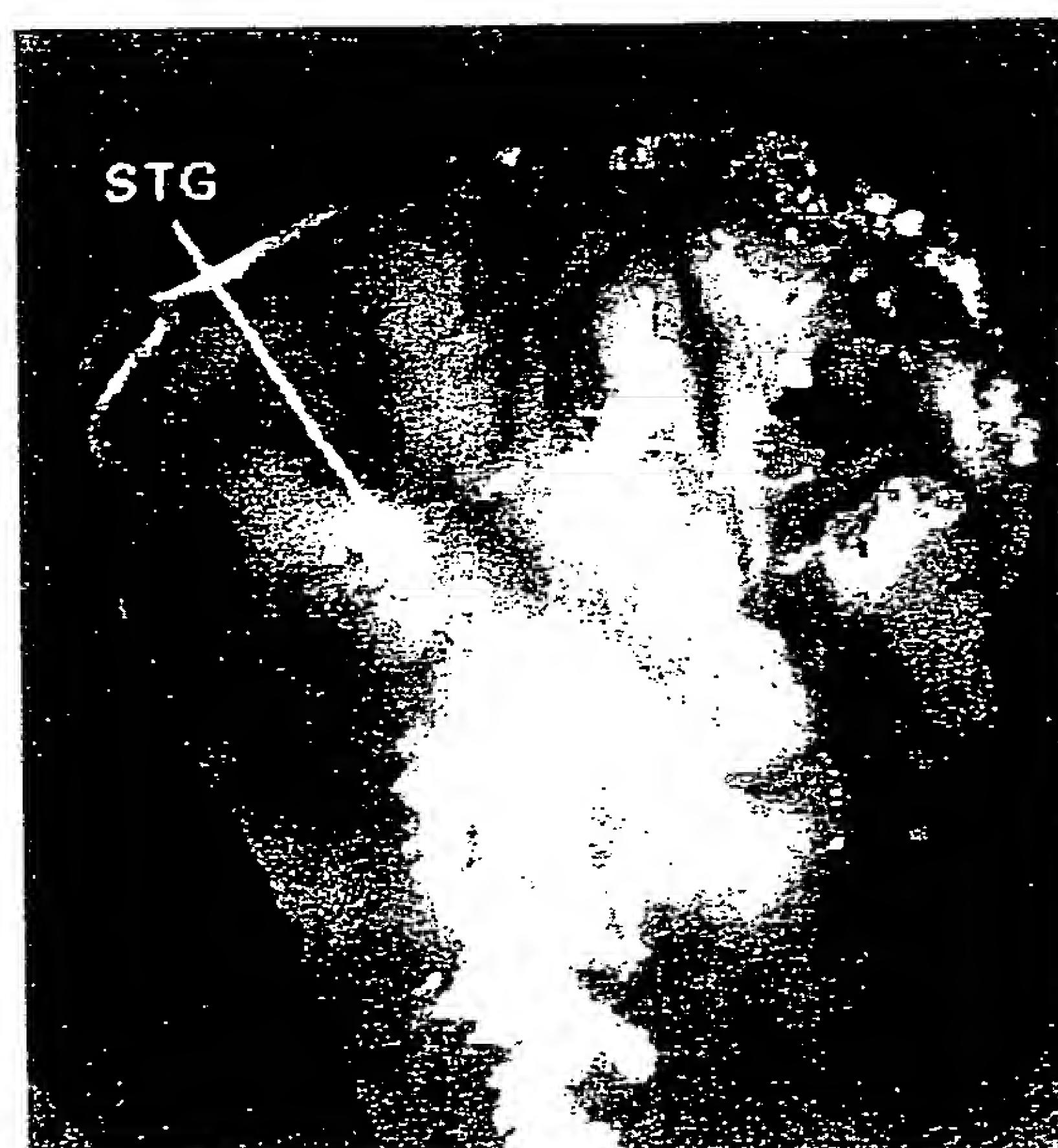

Fig. 33

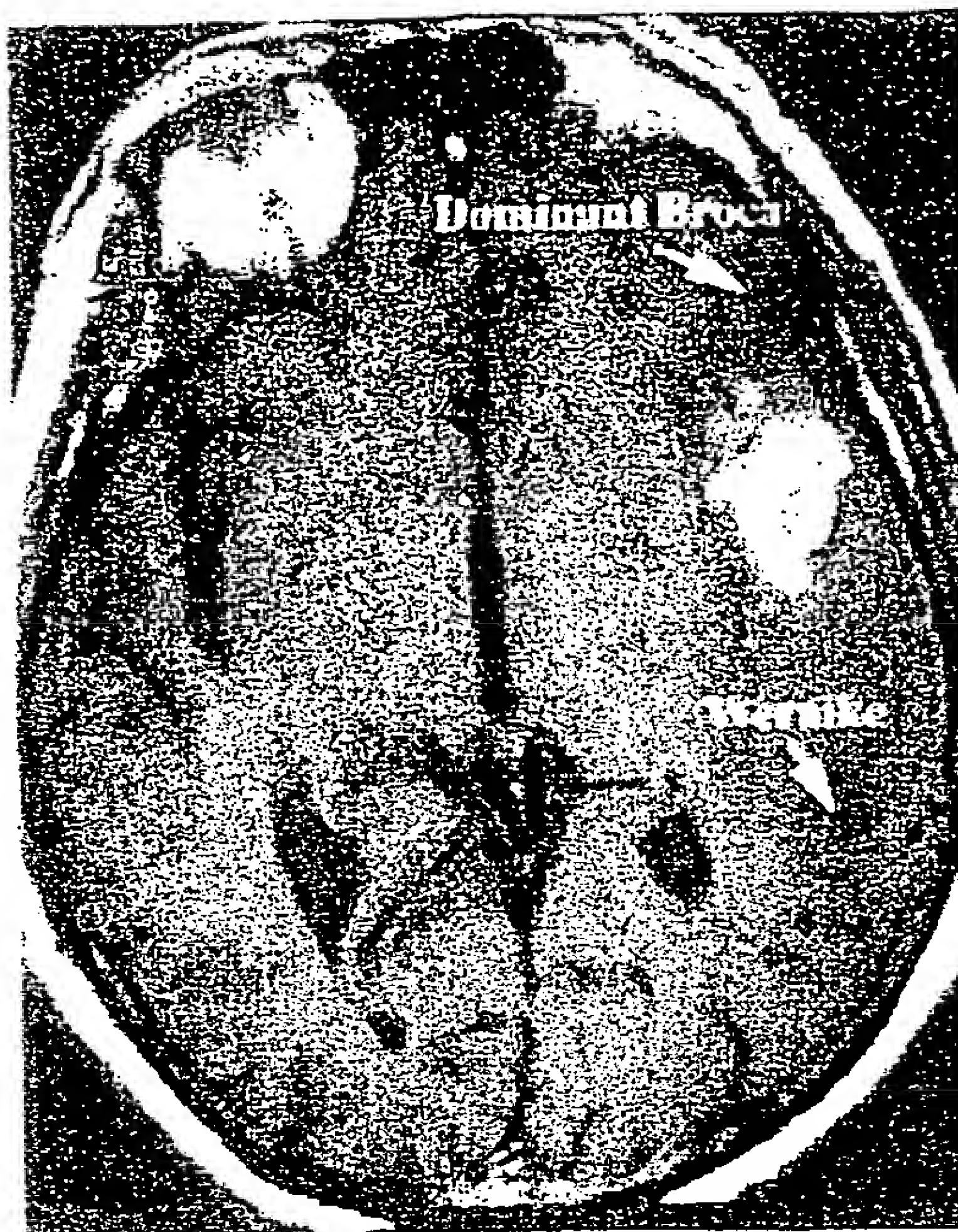

Fig. 34



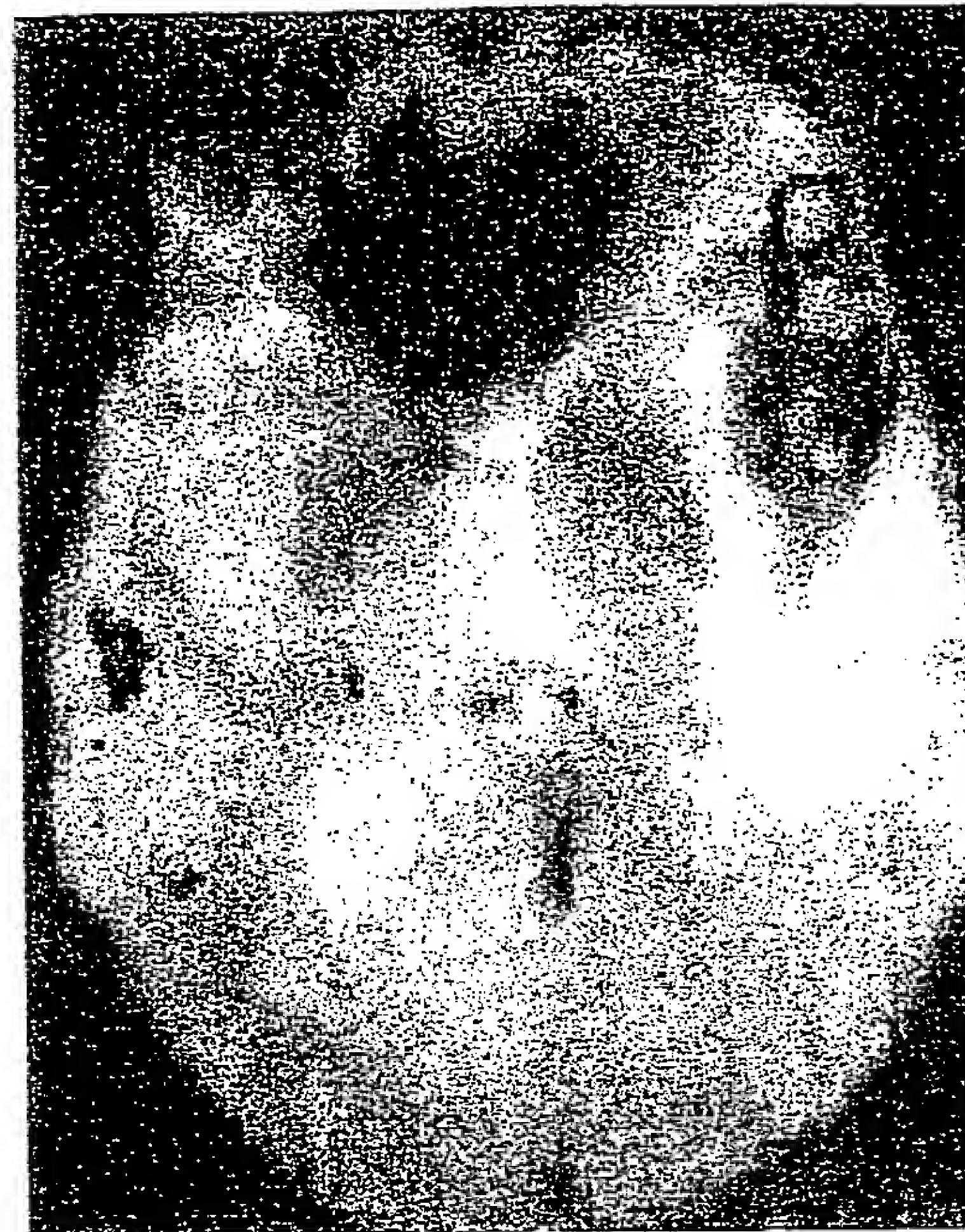

Fig. 35

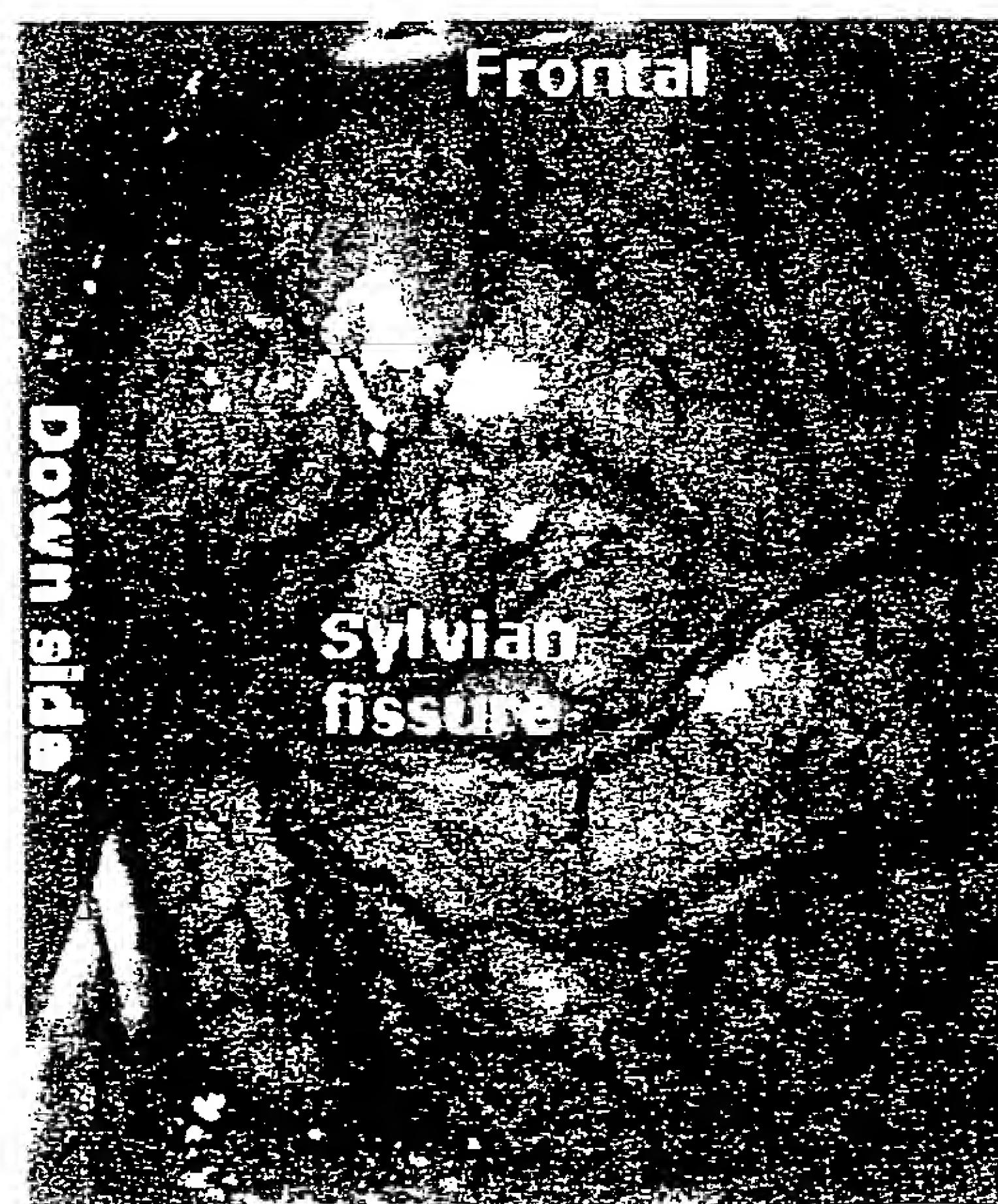

Fig. 36

Fig. 37



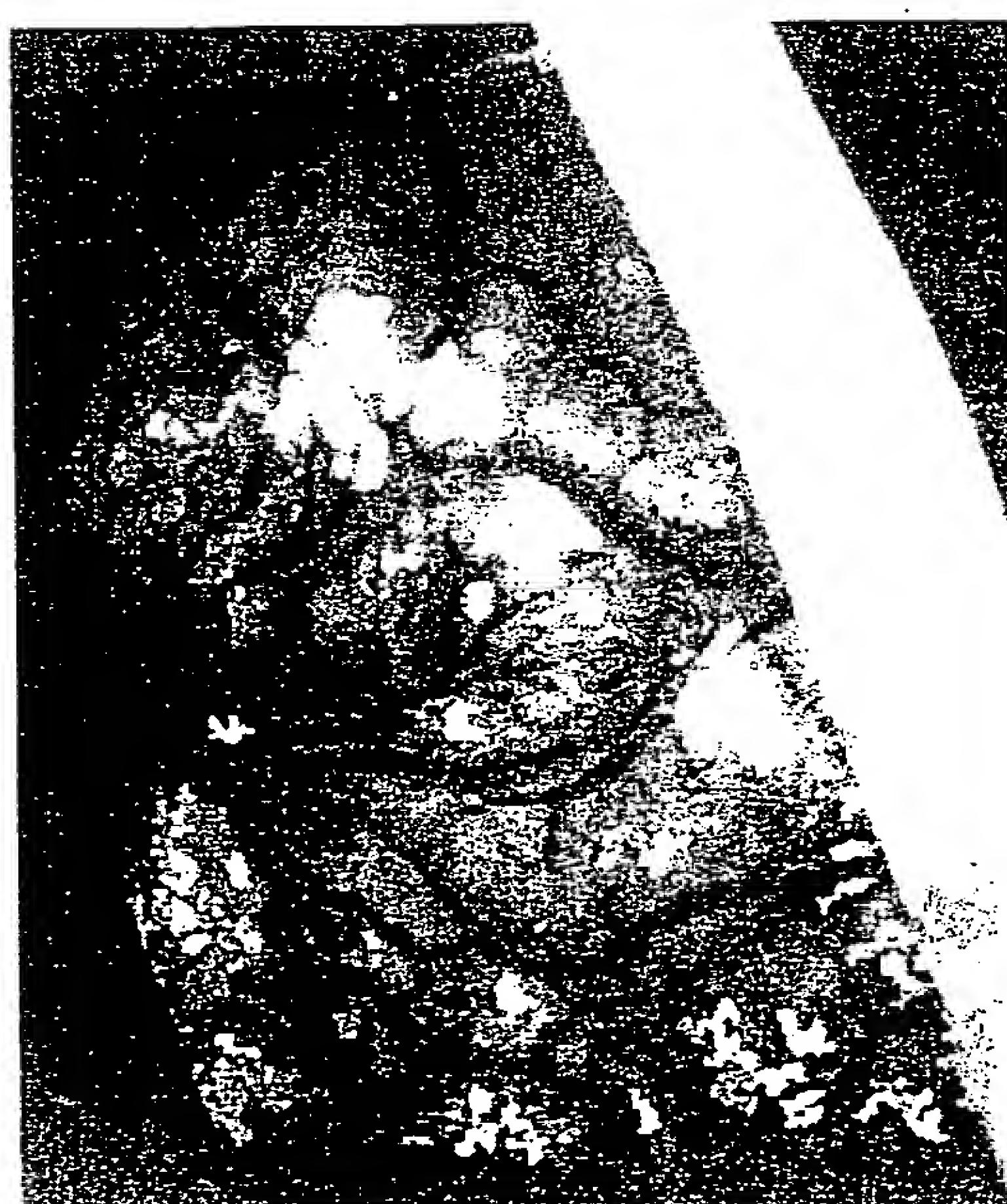

Fig. 38



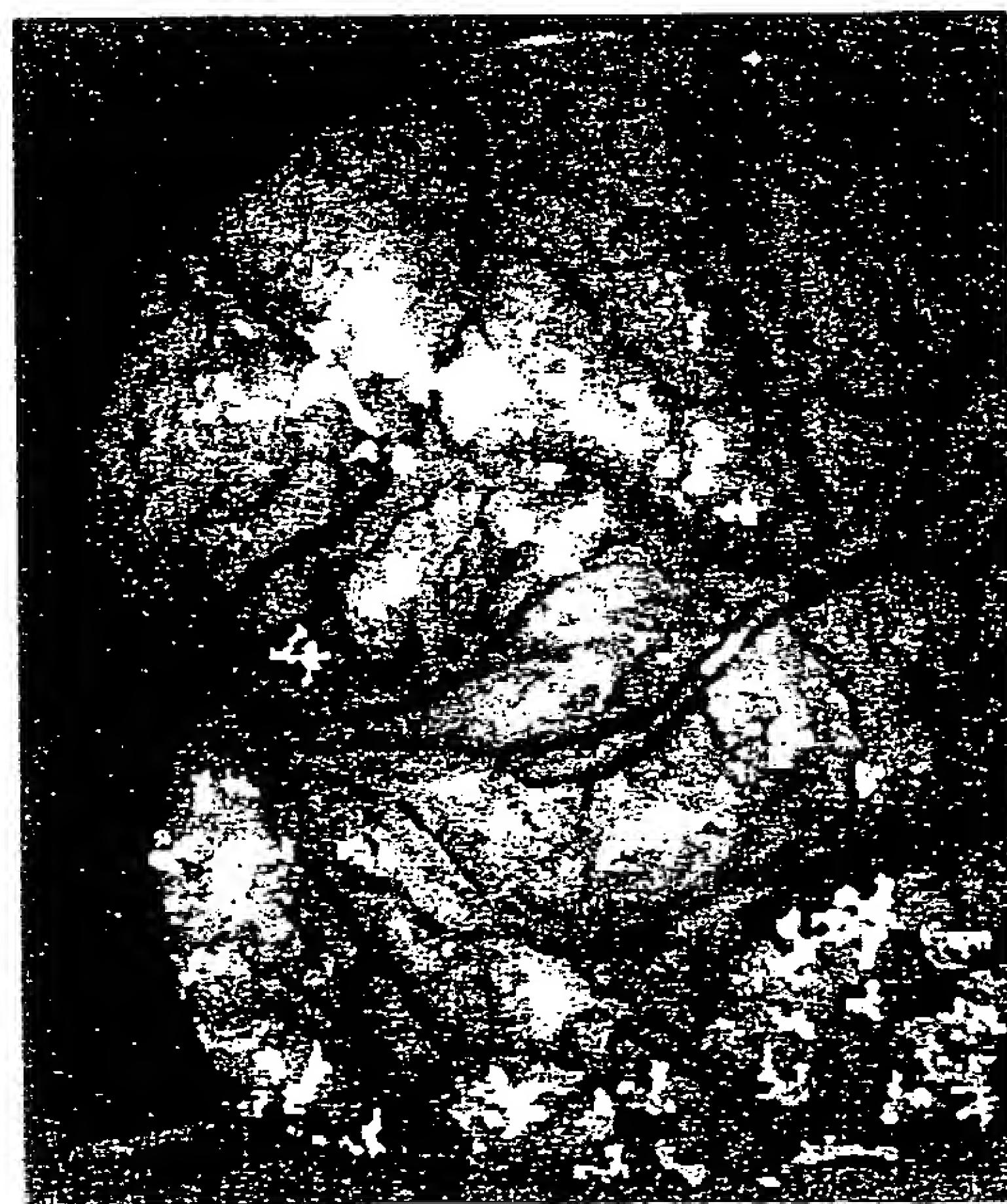

Fig. 39

FEB 19 2003



Fig. 40



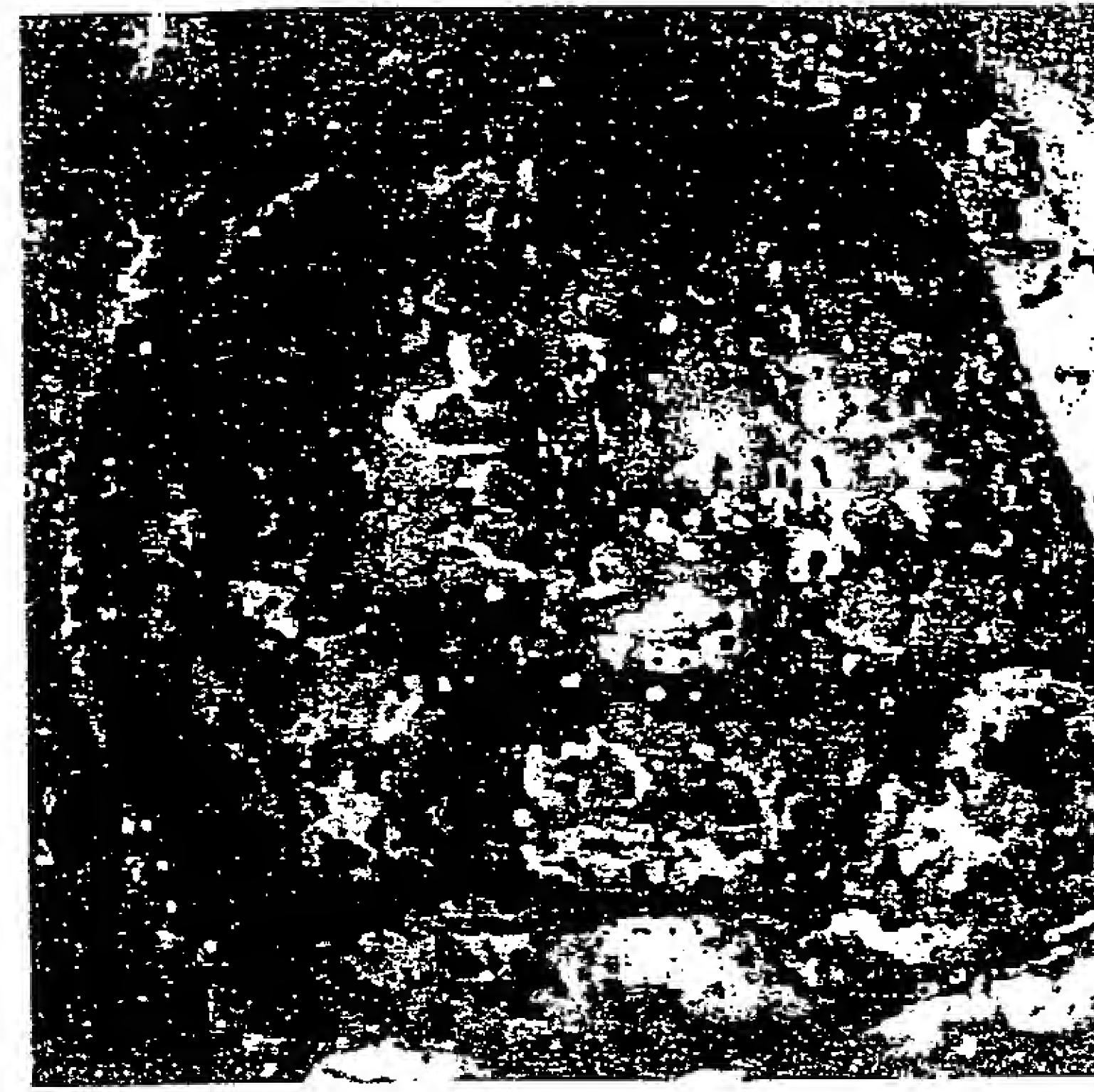

Fig. 41

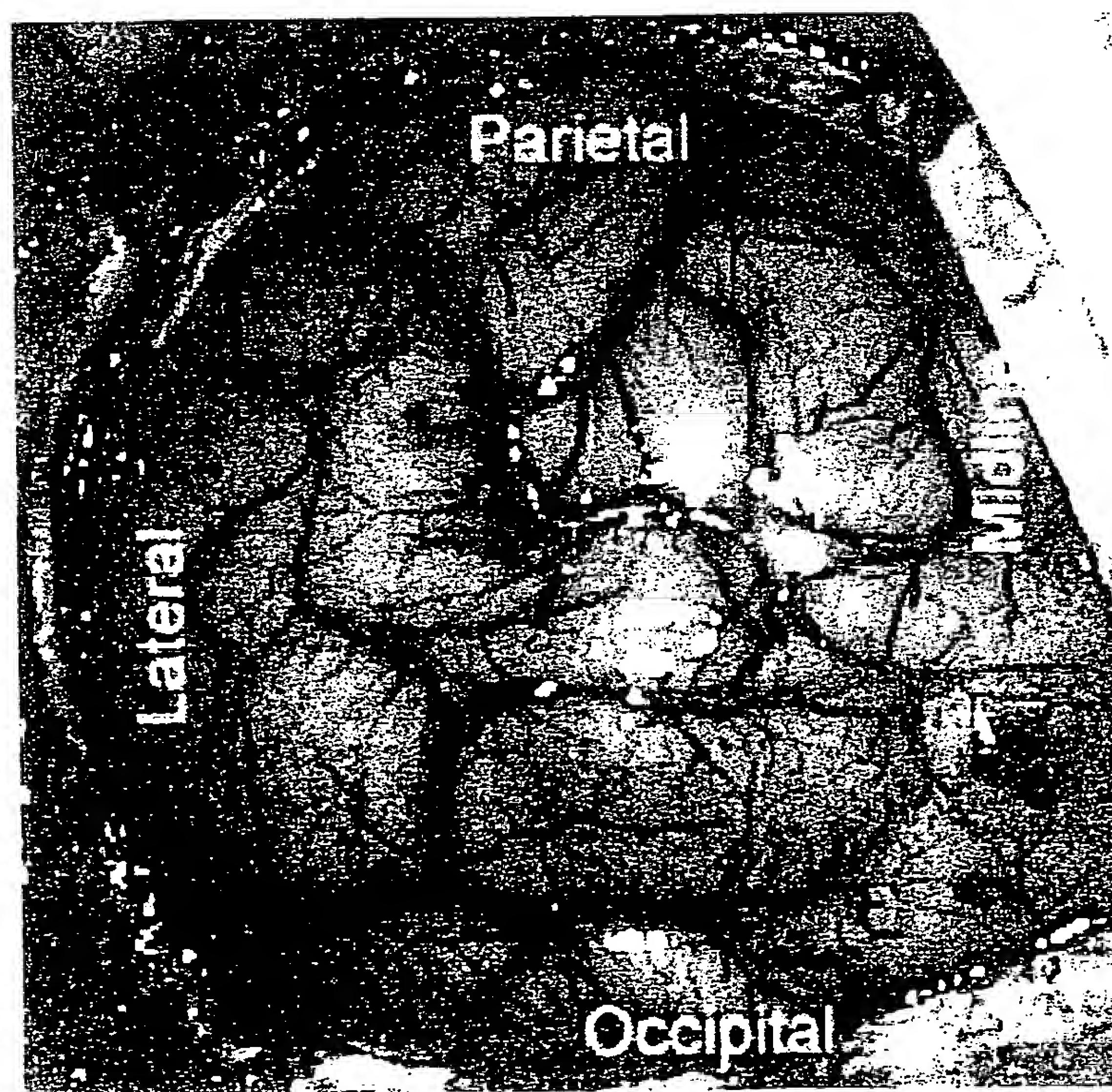

Fig. 42

FEB 19 2003



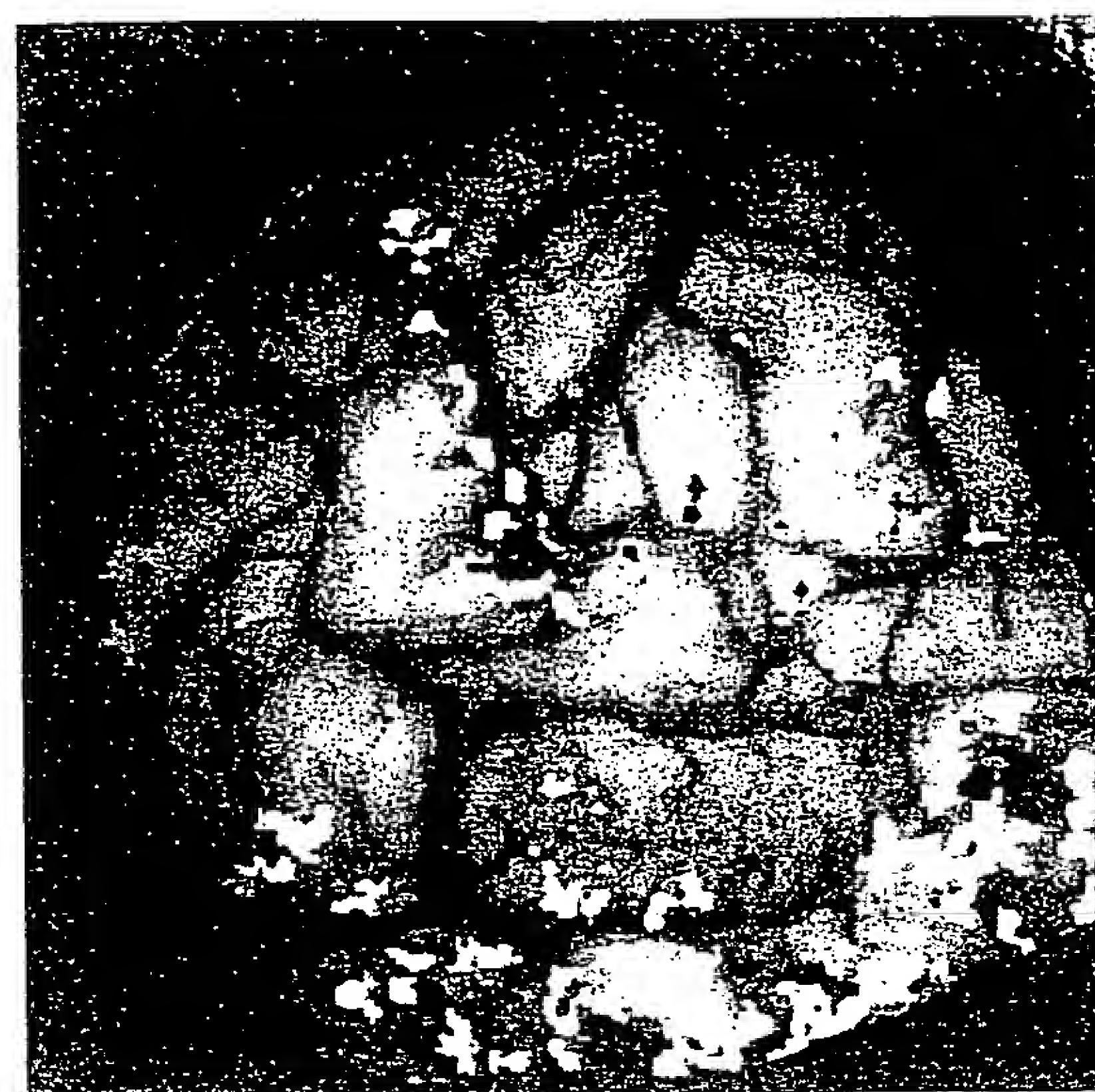

Fig. 43



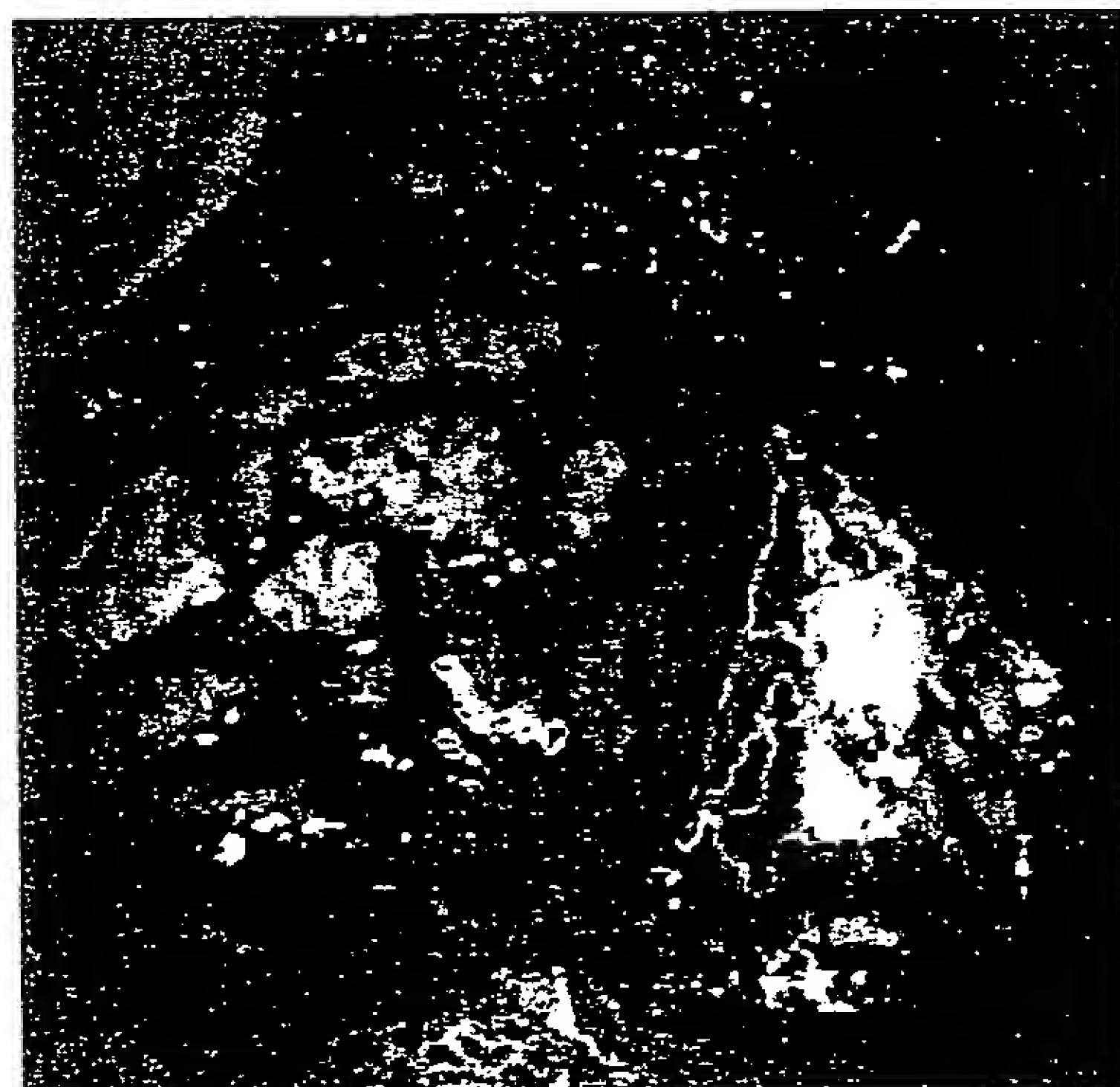

Fig. 44

Fig. 45

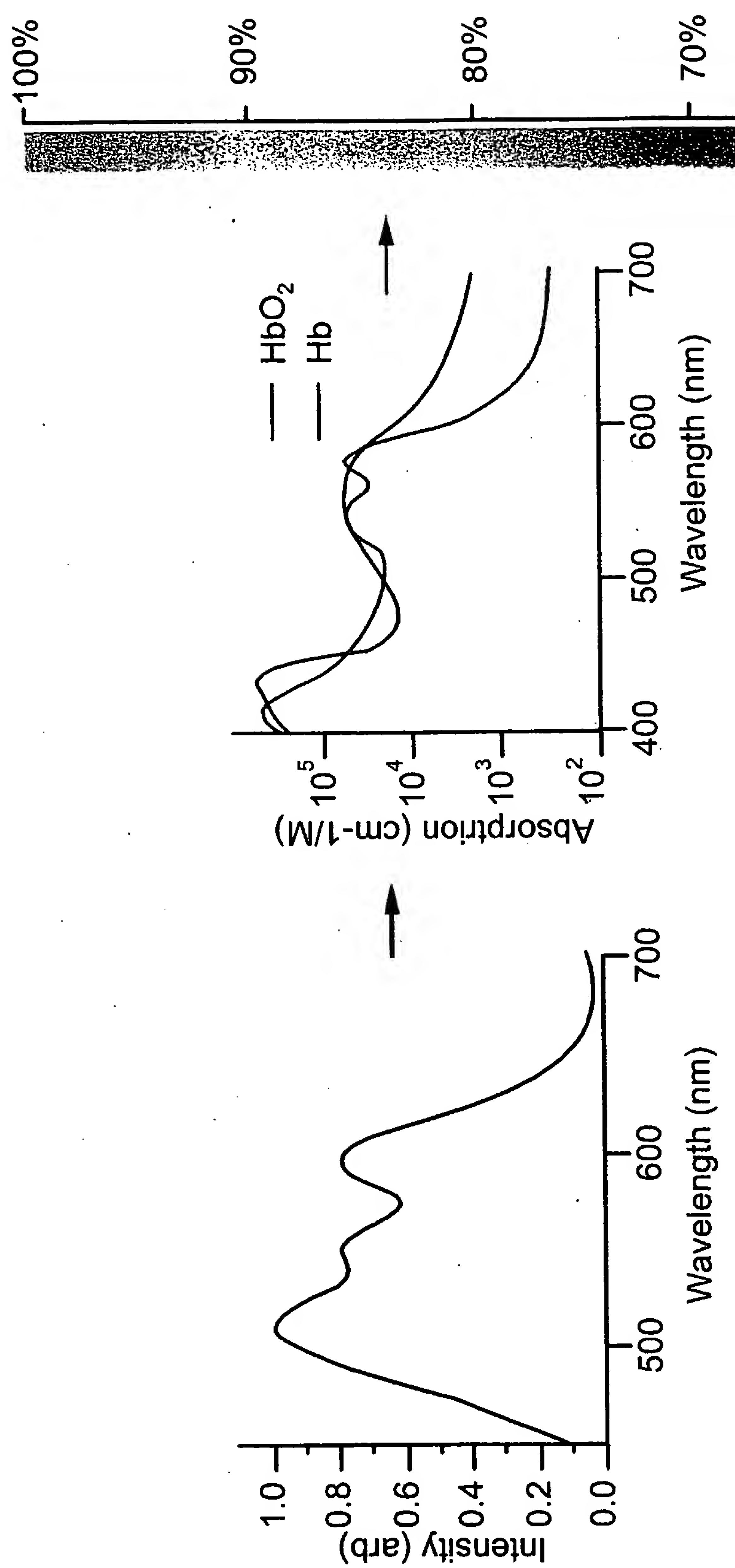

Fig. 46



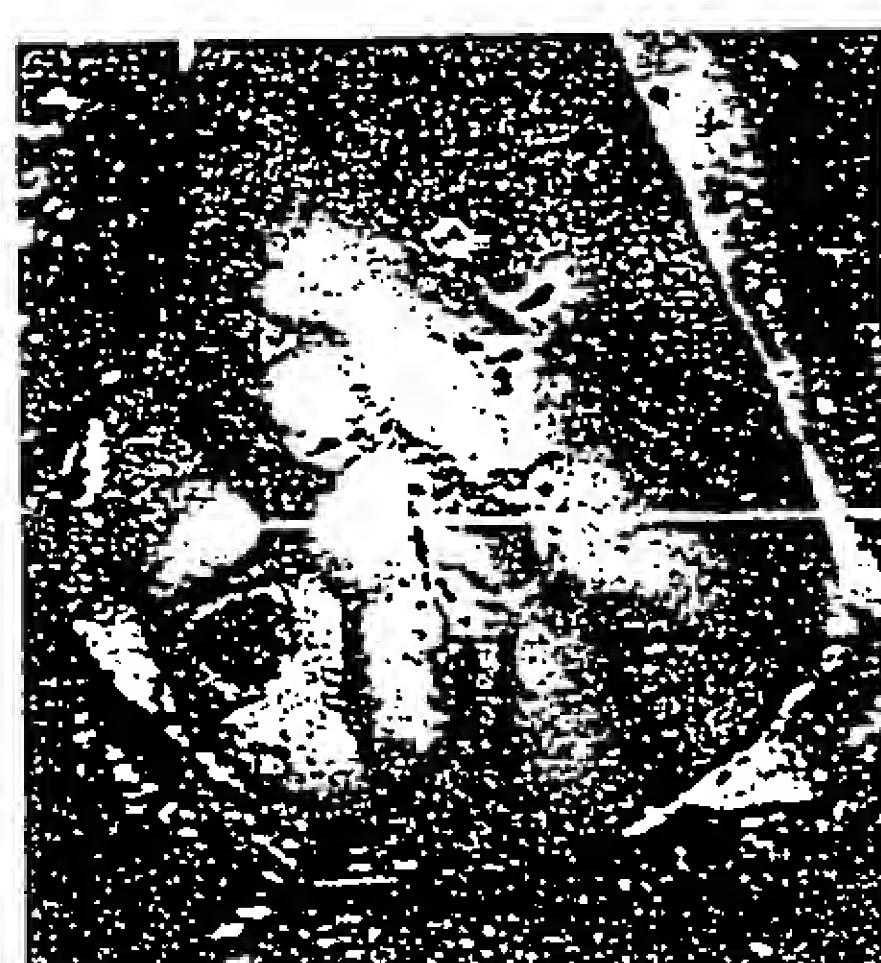

Fig. 47



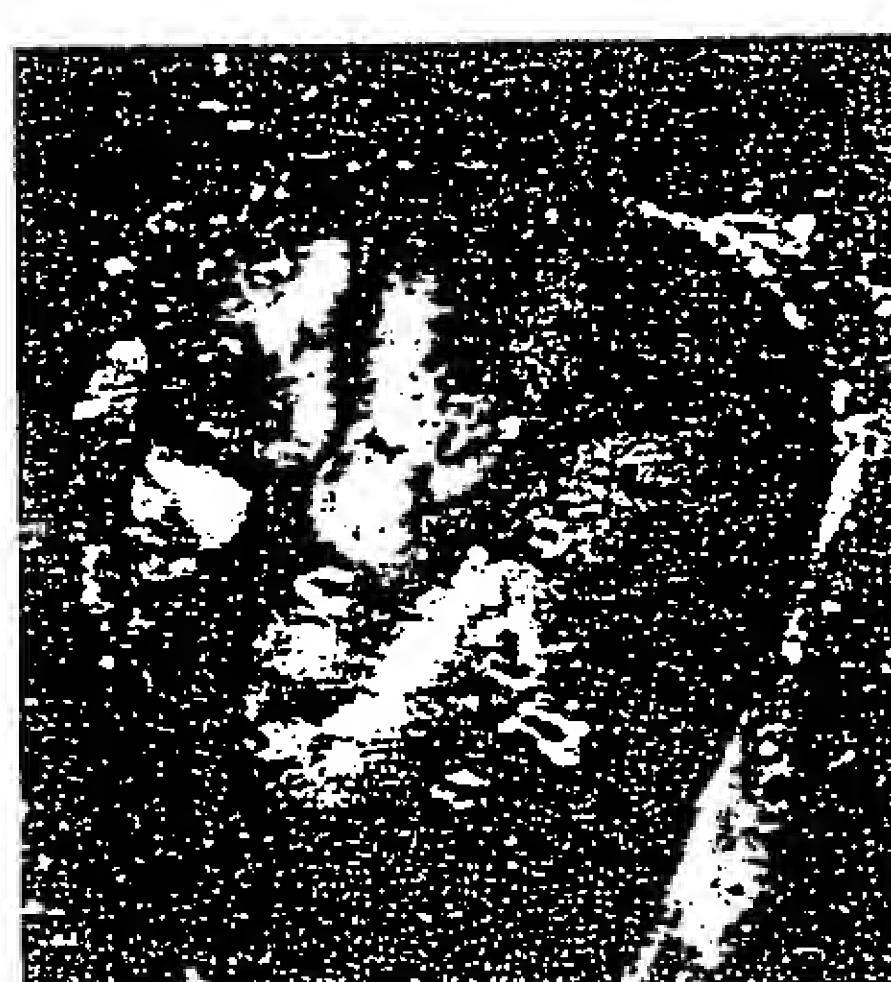

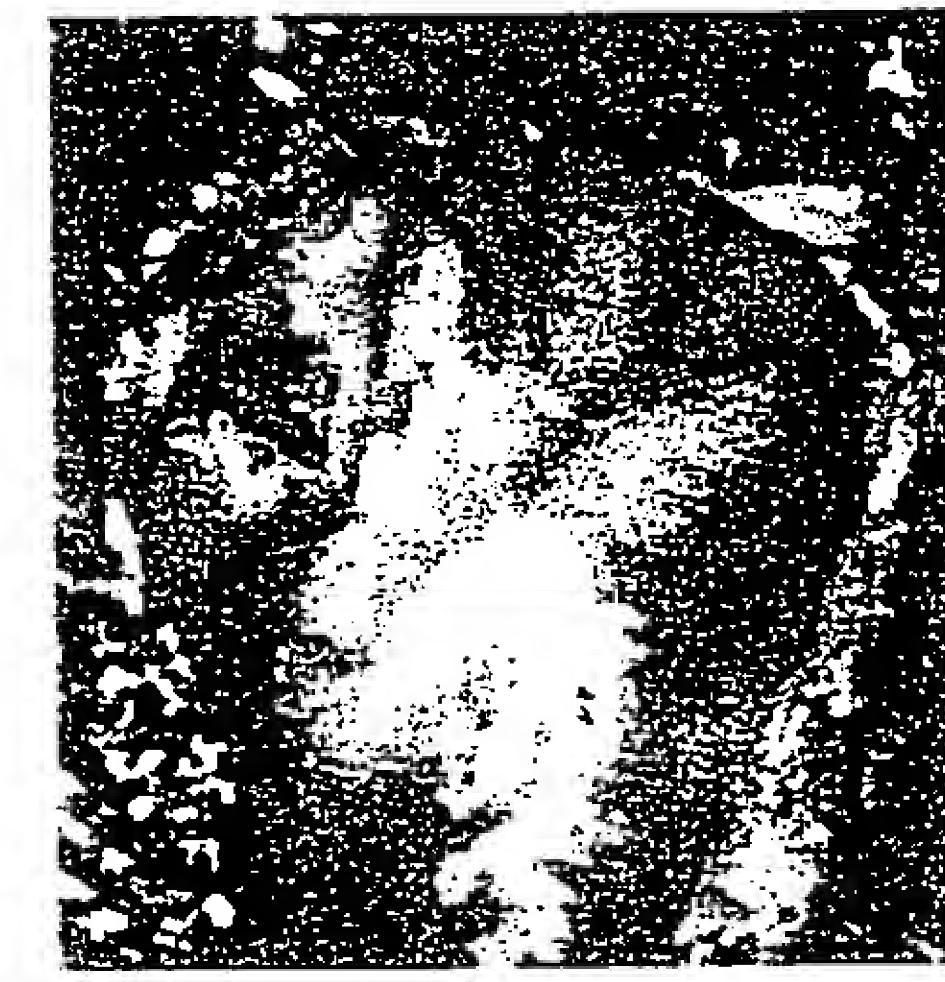

Fig. 48



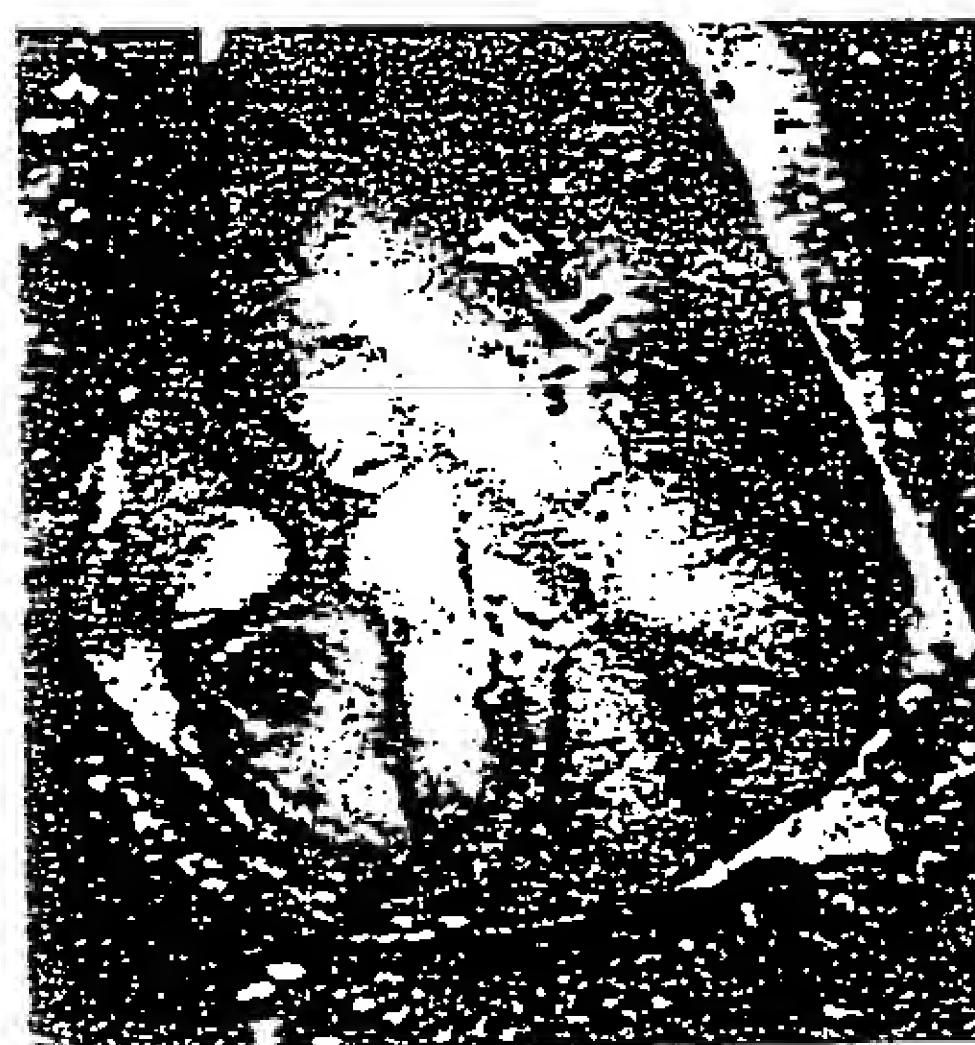

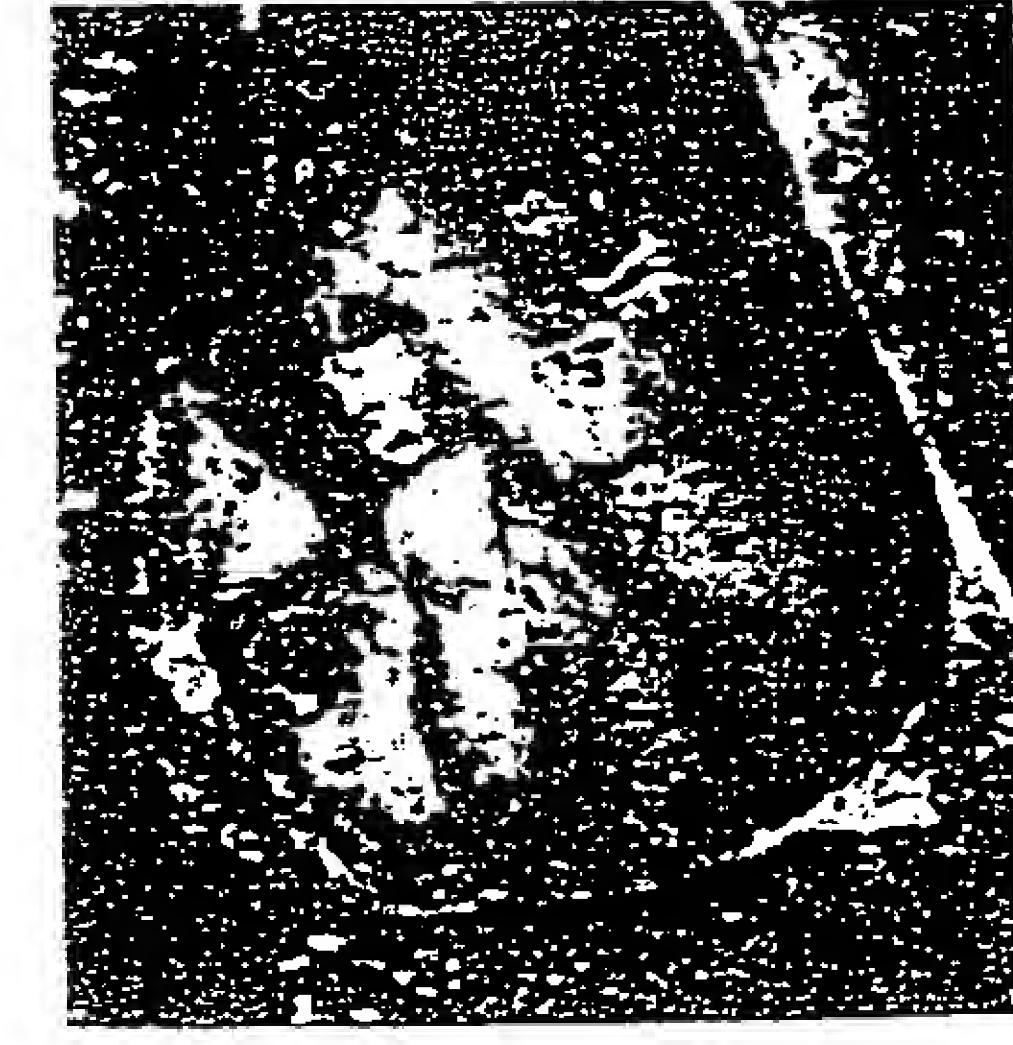

Fig. 49

FEB 19 2003

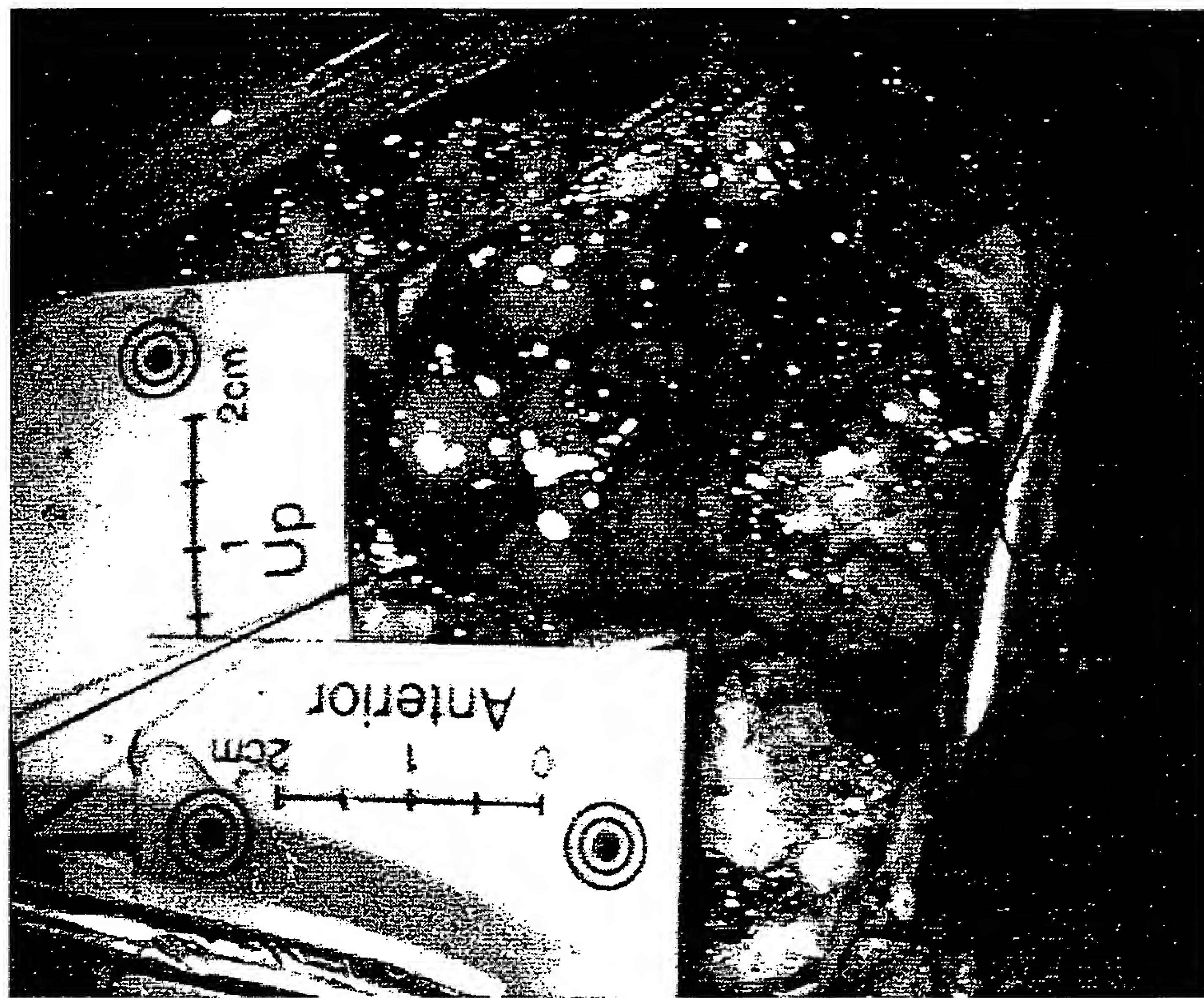

Fig. 50

FEB 19 2003

PATENT & TRADEMARK OFFICE



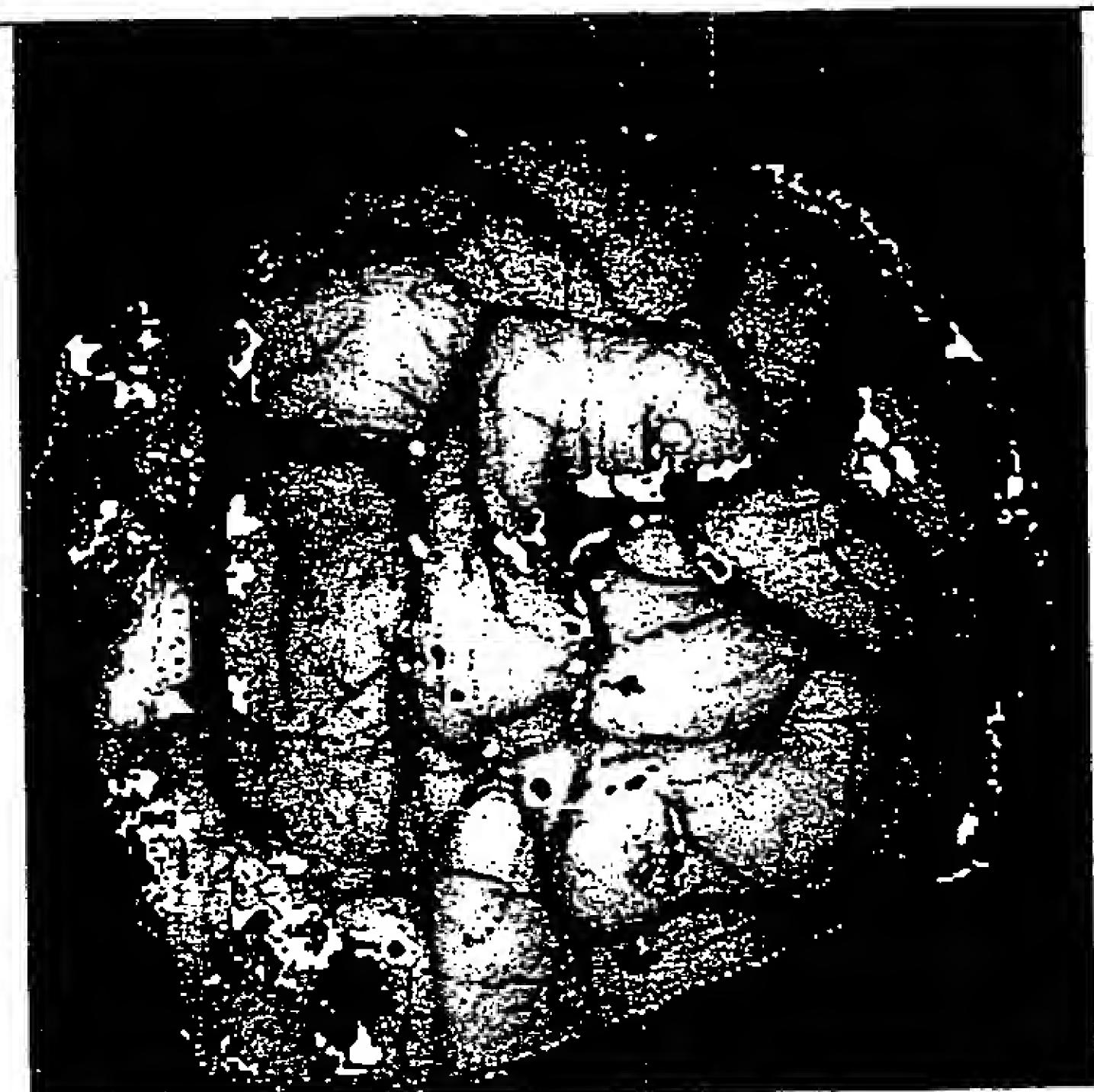

Fig. 51a



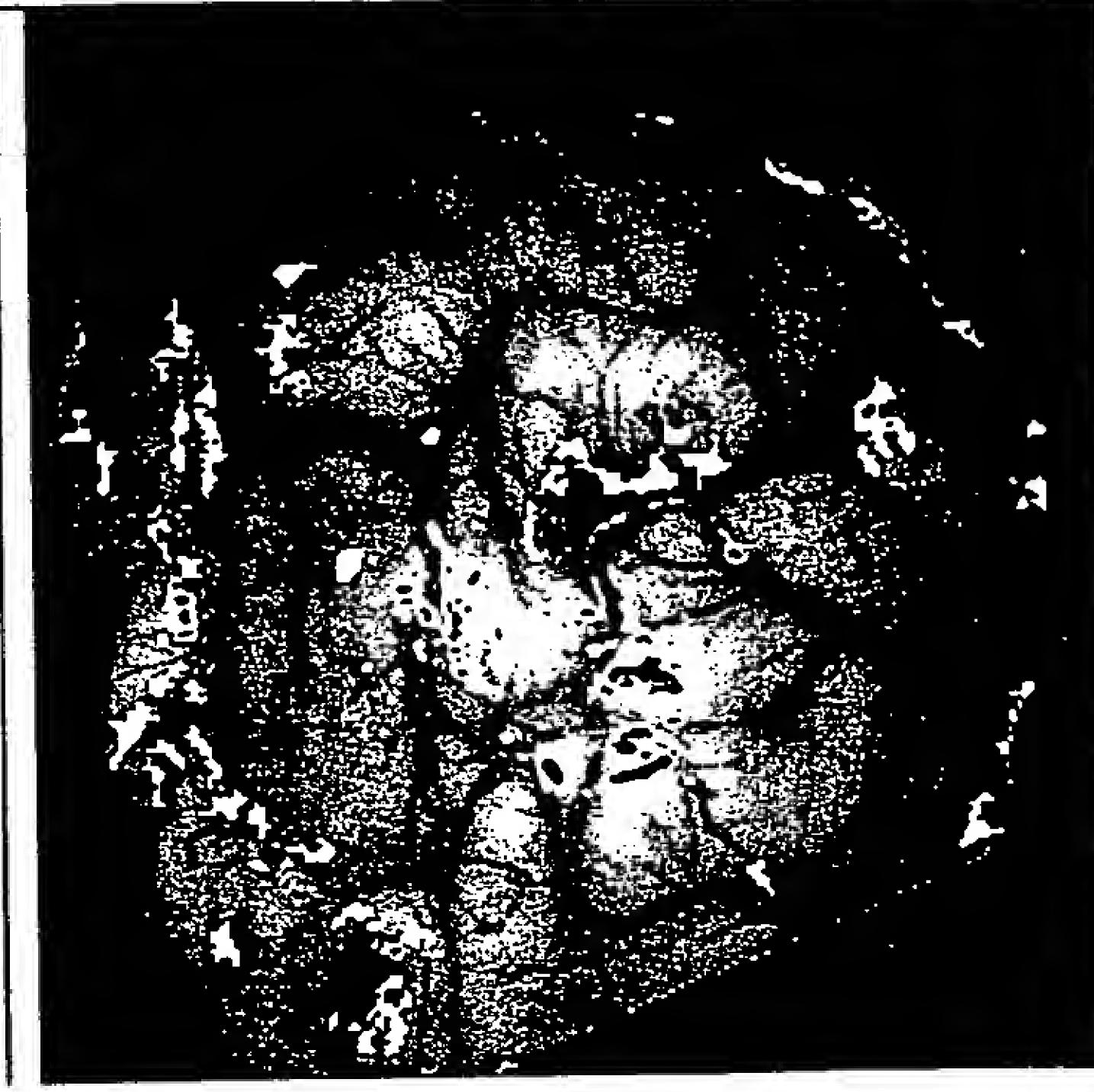

Fig. 51b



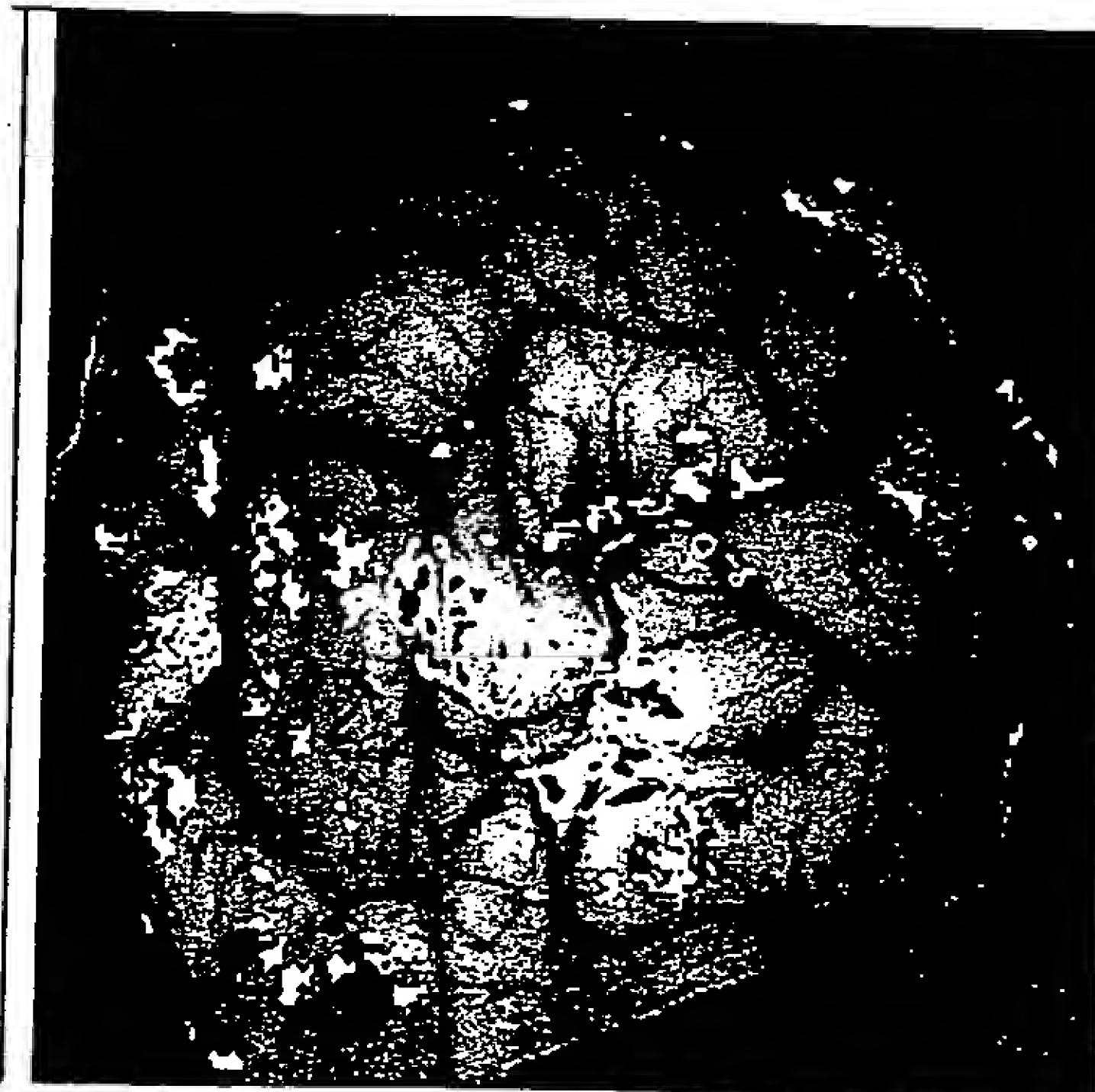

Fig. 51c



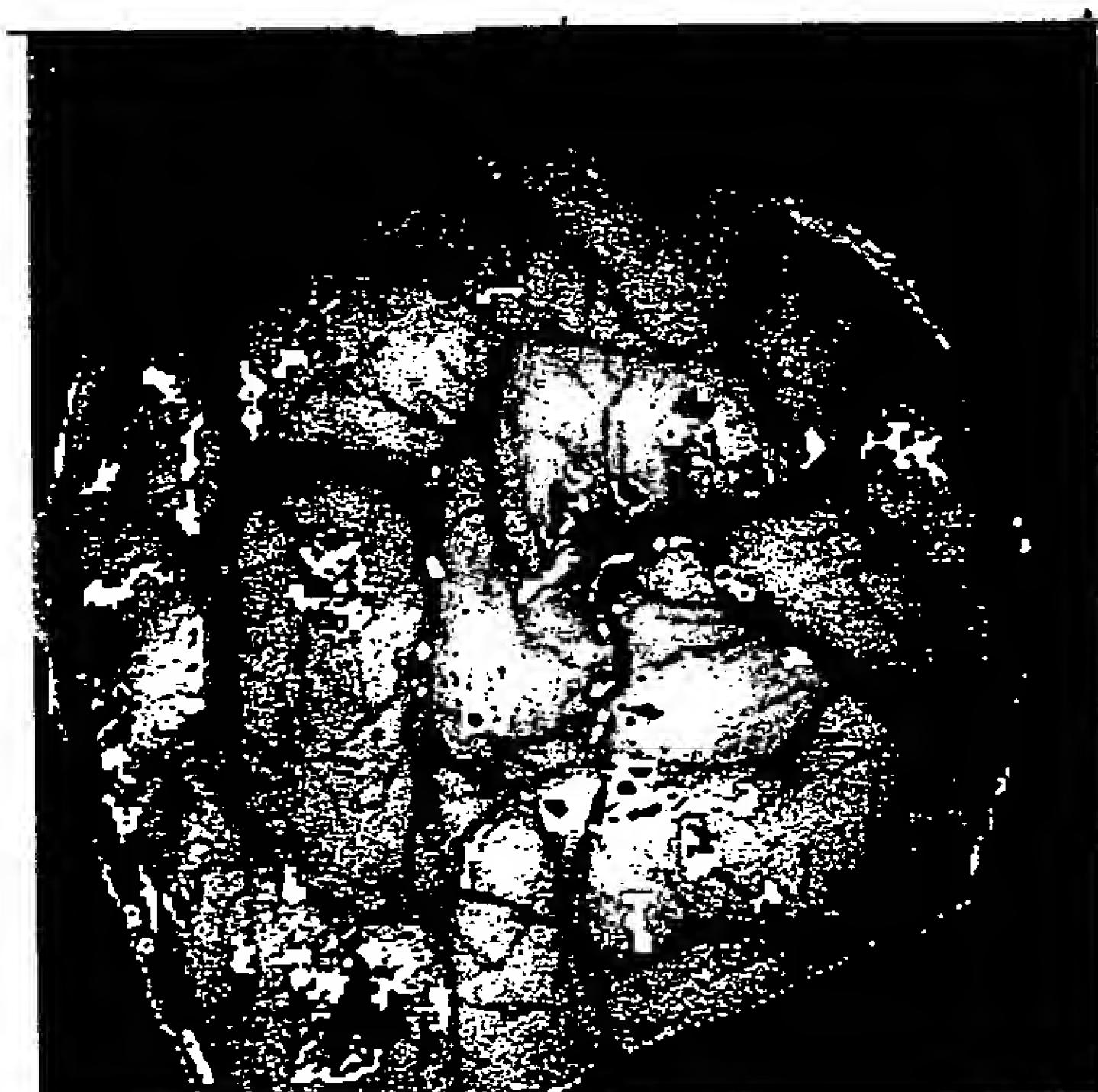

Fig. 51d

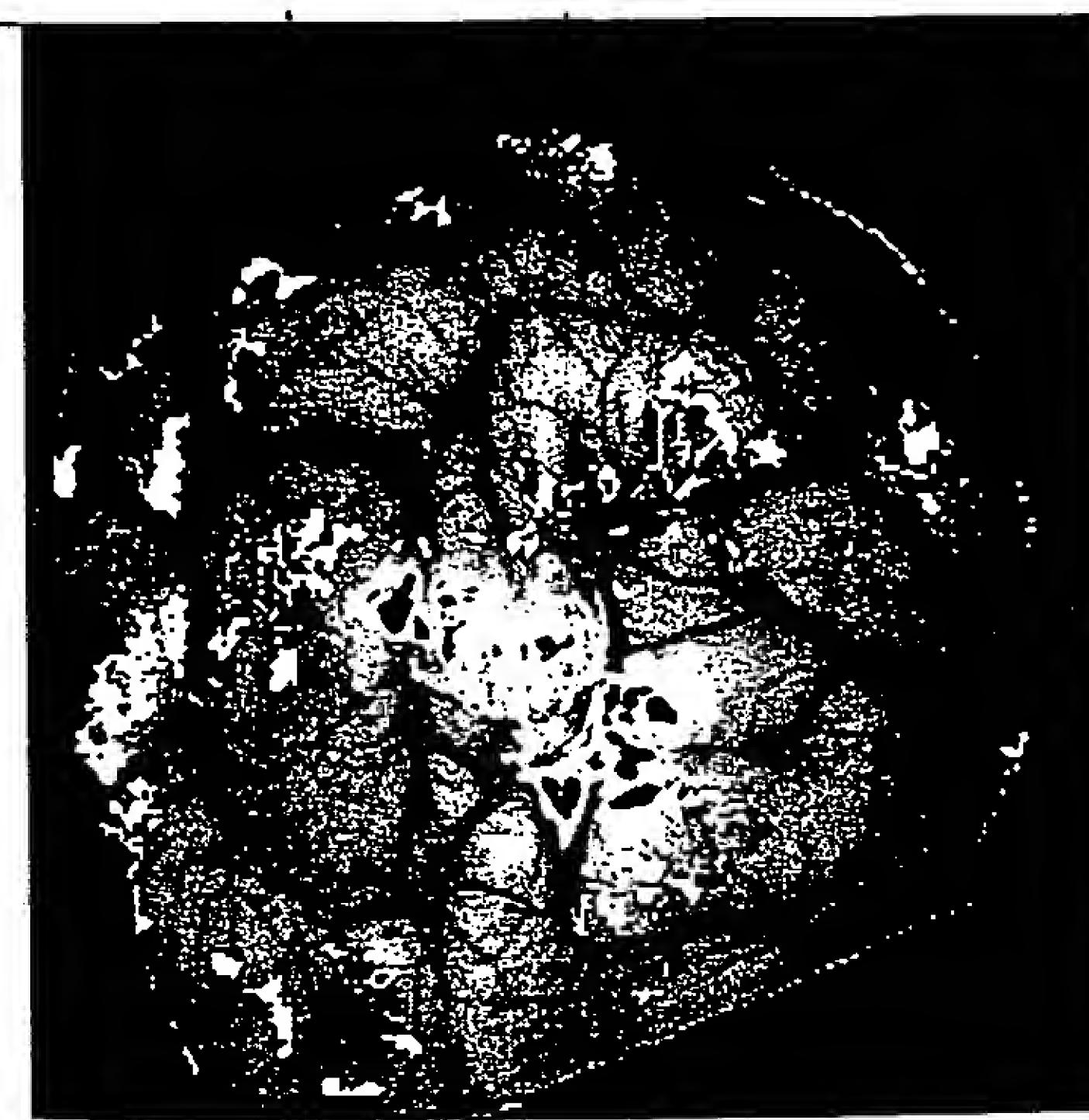

Fig. 51e



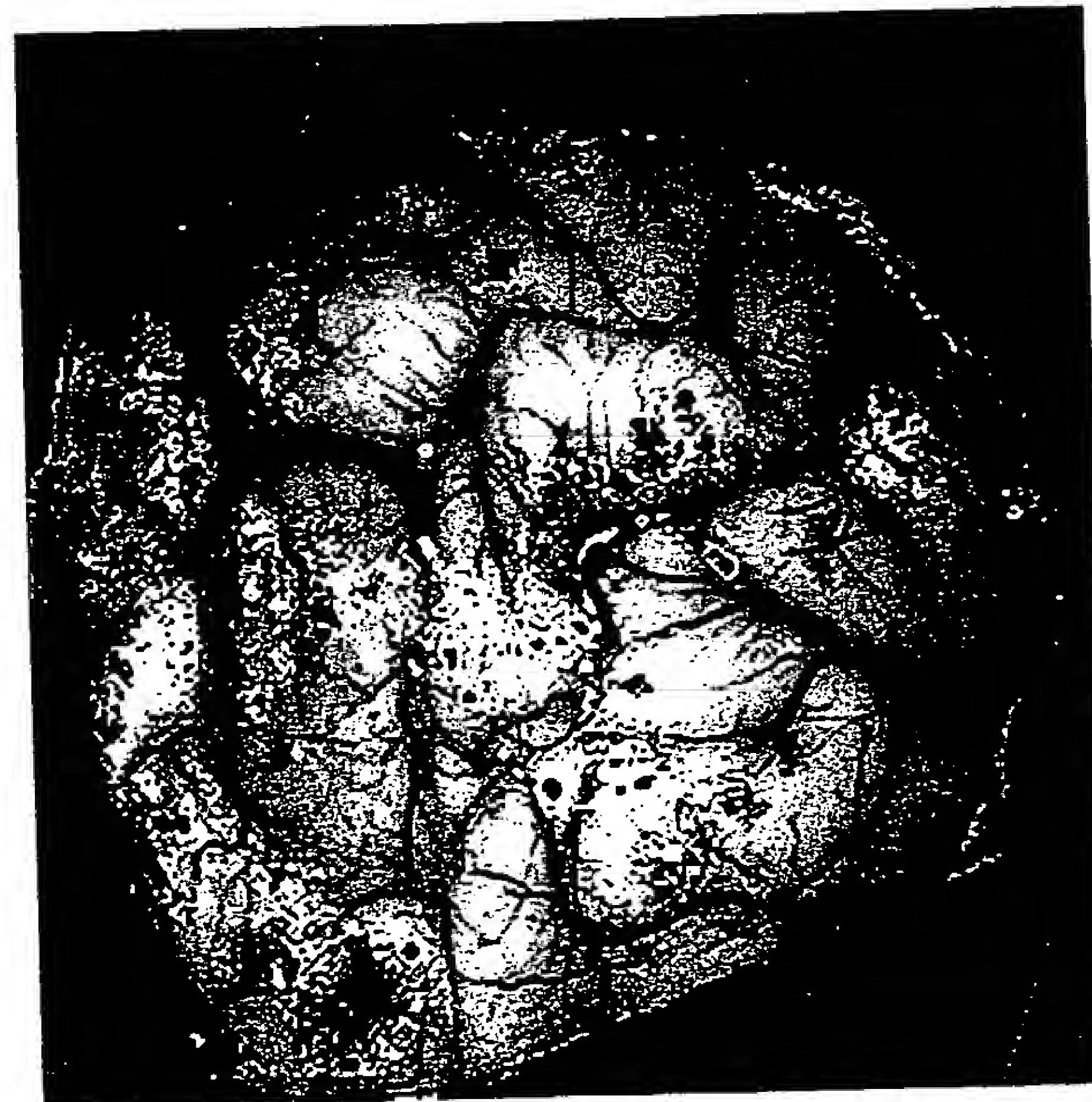

Fig. 52